Unidad de Anatomía Veterinaria UST. Santiago

Anatomía 1



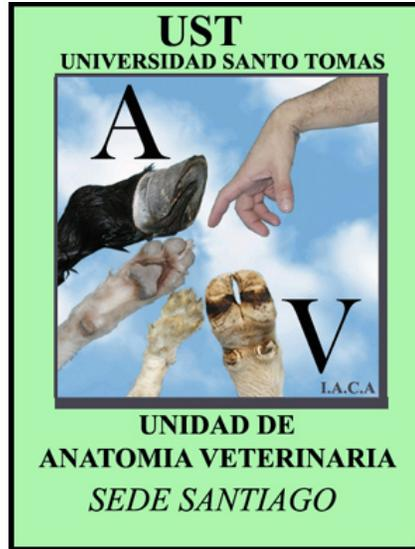

Sesión 7

Sistema nervioso Central y meninges.

Dr. Ismael Concha A.

Sistema nervioso

División anatómica

- * Sistema nervioso Central (SNC)**
 - Encéfalo**
 - Médula espinal**

- * Sistema nervioso periférico (SNP)**
 - Nervios craneales**
 - Nervios espinales**
 - Nervios y troncos del SNA**

Sistema nervioso

División funcional

- * Sistema nervioso somático (SNS)
(voluntario , m. Estriado esquelético)
- * Sistema nervioso autónomo (SNA)
(involuntario o vegetativo , m. Liso,
estriado cardíaco y glándulas)
 - S.N Simpático
 - S.N Parasimpático

Systema nervosum autonomicum

- Pars parasympathica:
 - Neuronum praeganglionare
 - - - Neuronum postganglionare
- Pars sympathica:
 - Neuronum praeganglionare
 - - - Neuronum postganglionare



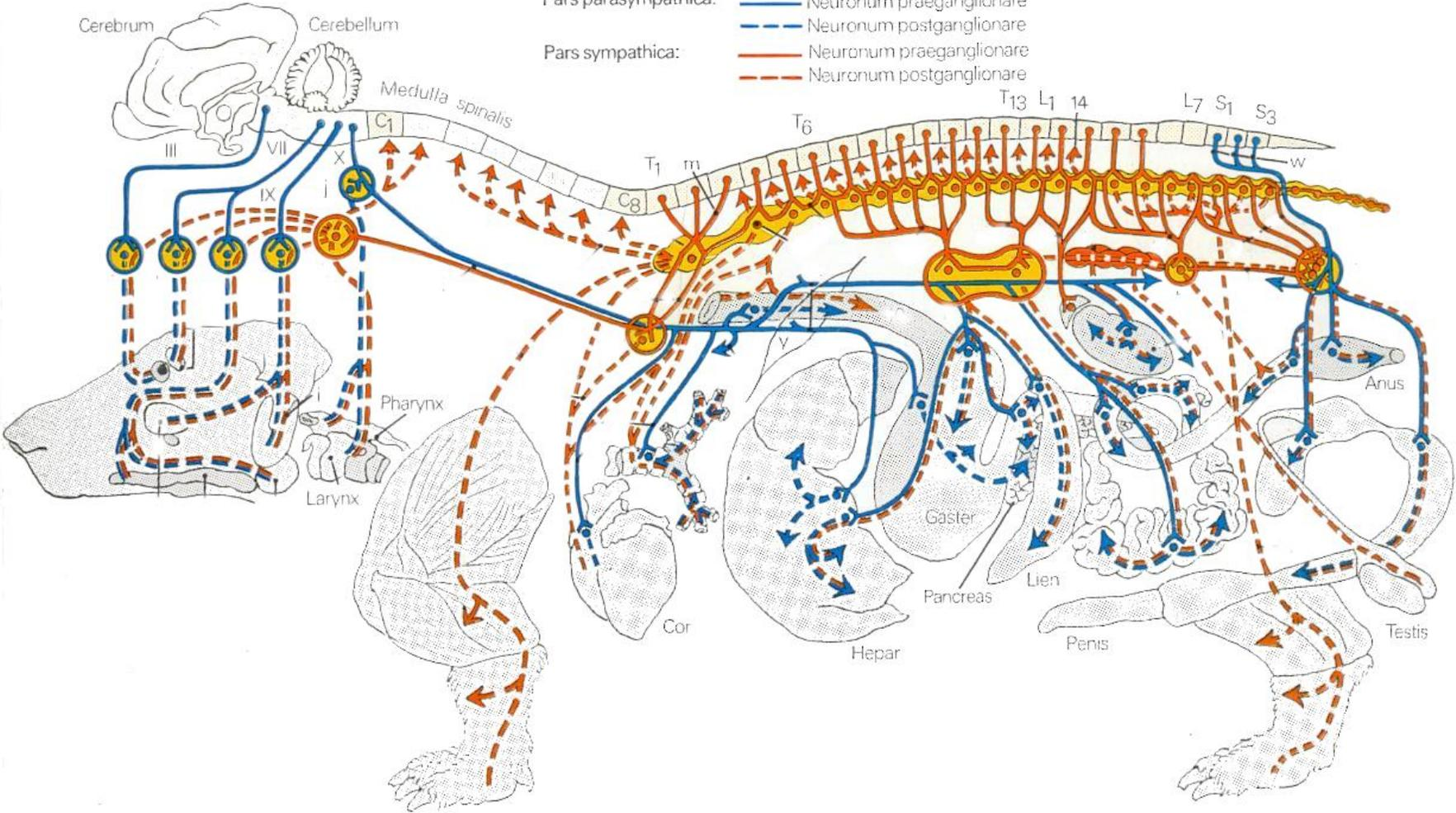

VÍAS NERVIOSAS



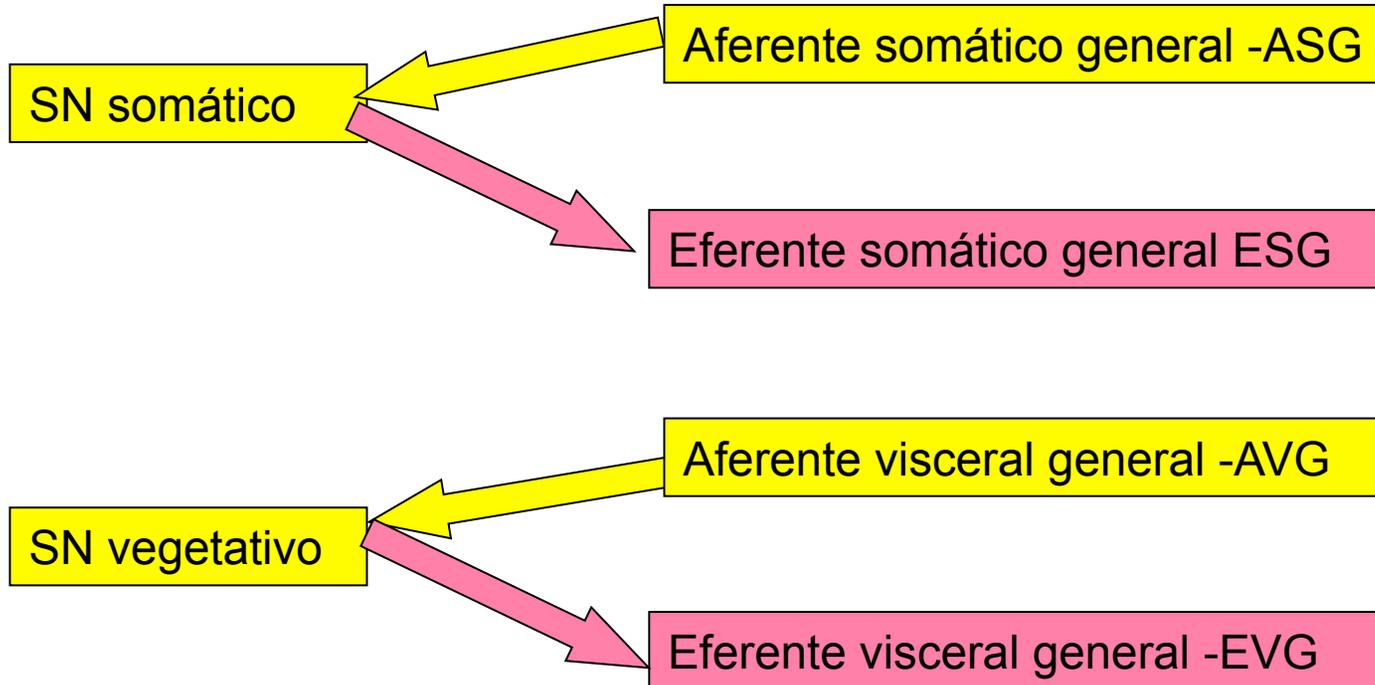

Neurona

- Somas

- Axones

**Somas y
axones**

SNC

M. Gris
Núcleo
Corteza

M. blanca, Tracto,
funículo, fascículo,
lemnisco, pedúnculo
Fibras:

Formación
reticular

-asociación
-proyección
-comisural

SNP

Ganglio

Nervio

Raíz,
Tronco





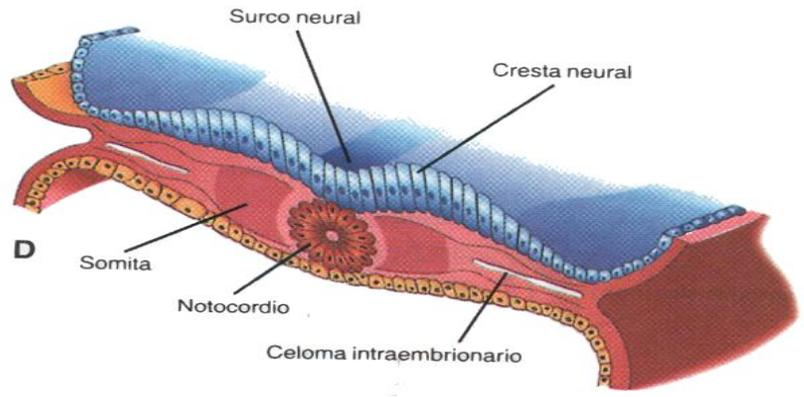

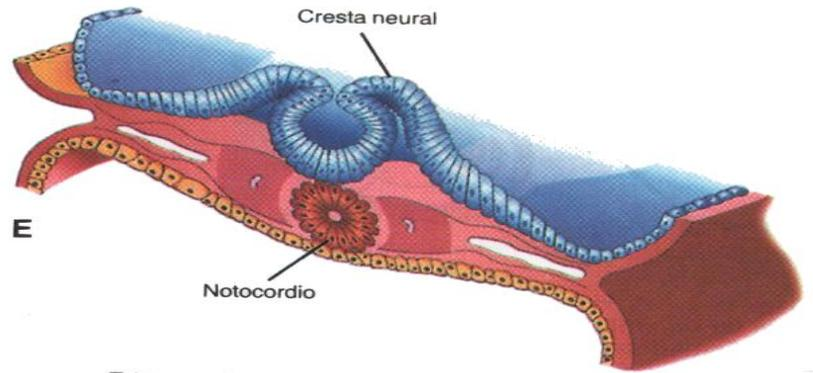

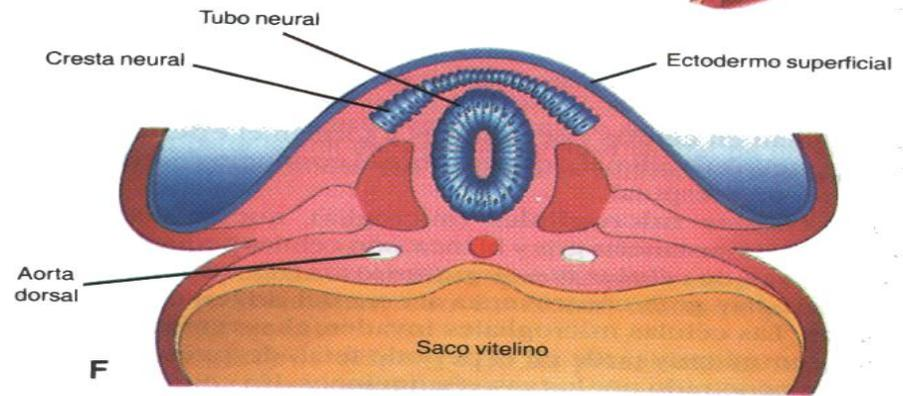

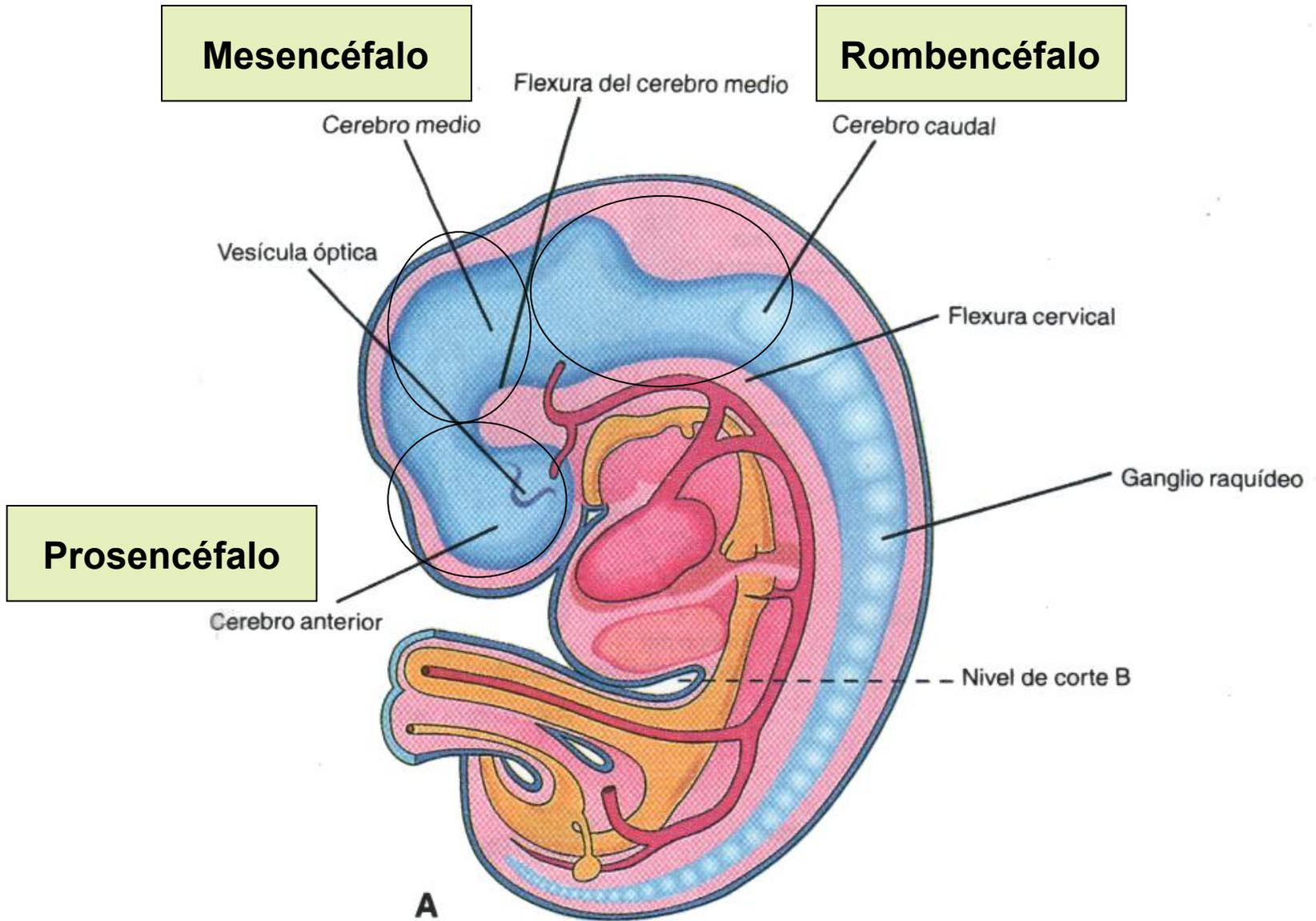

Vesículas encefálicas

Primarias

- **Rombencéfalo**

- **Mesencéfalo**

- **Prosencéfalo**

Secundarias

- **Mielencéfalo**

(Méd. Oblonga)

- **Metencéfalo**

(Puente)

- **Cerebelo**

- **Diencéfalo**

- **Telencéfalo**

Encéfalo

Tronco encefálico

Mielencéfalo, Metencéfalo

mesencéfalo y diencéfalo

Cerebelo

Cerebro Telencéfalo

Cerebro





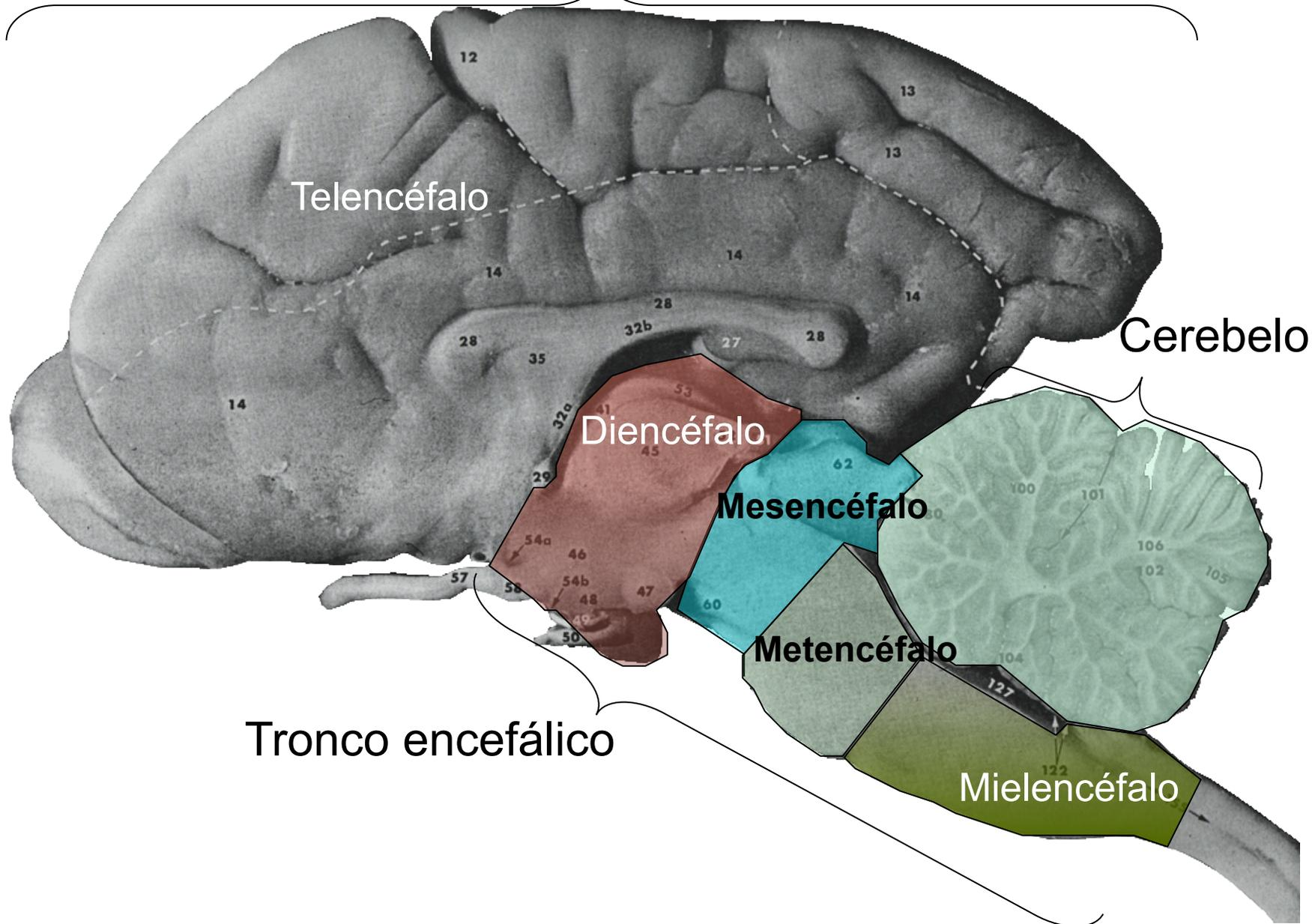

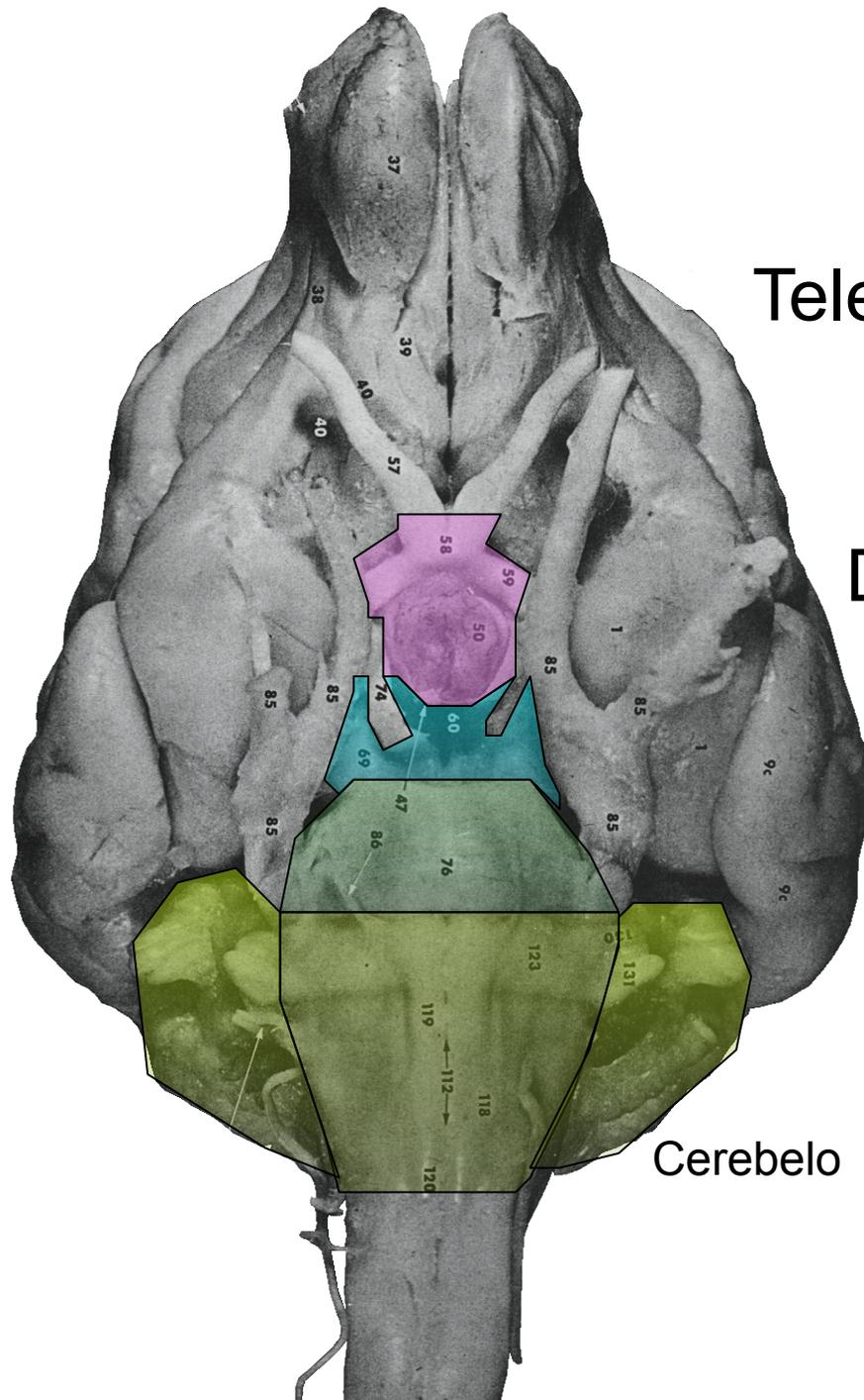

Telencéfalo

Diencéfalo

Mesencéfalo

Metencéfalo

Mielencéfalo

Cerebelo

Tronco encefálico

Funciones generales:

- 1- Vegetativas
- 2- Integración de los movimientos
- 3- Movimientos oculares
- 4- Sistema de activación de la corteza cerebral

MIELENCÉFALO

VISTA VENTRAL



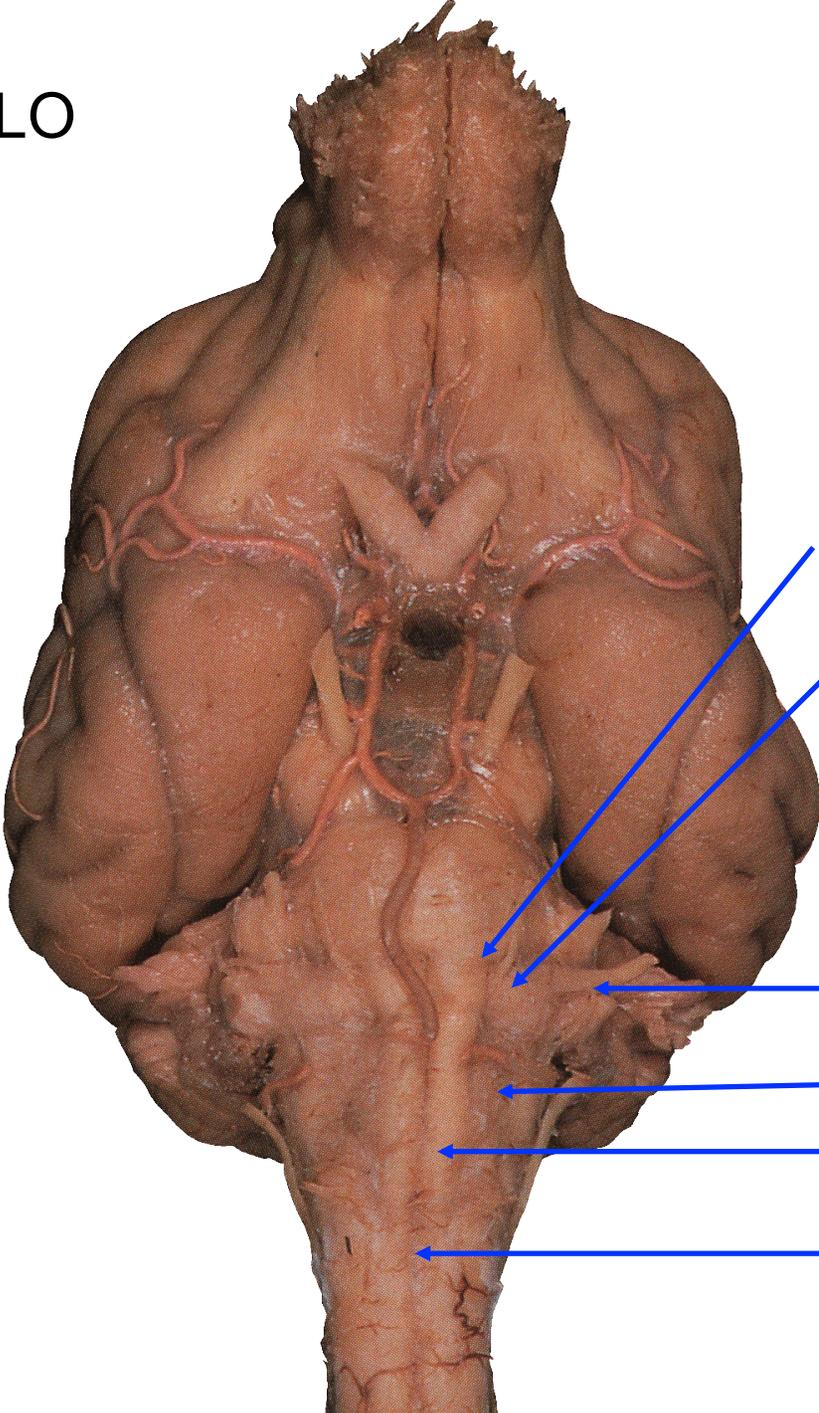

Surco bulbo pontino

Cuerpo trapezoidal

NC VII, y VIII

Núcleo olivar

Pirámide

Decusación piramidal



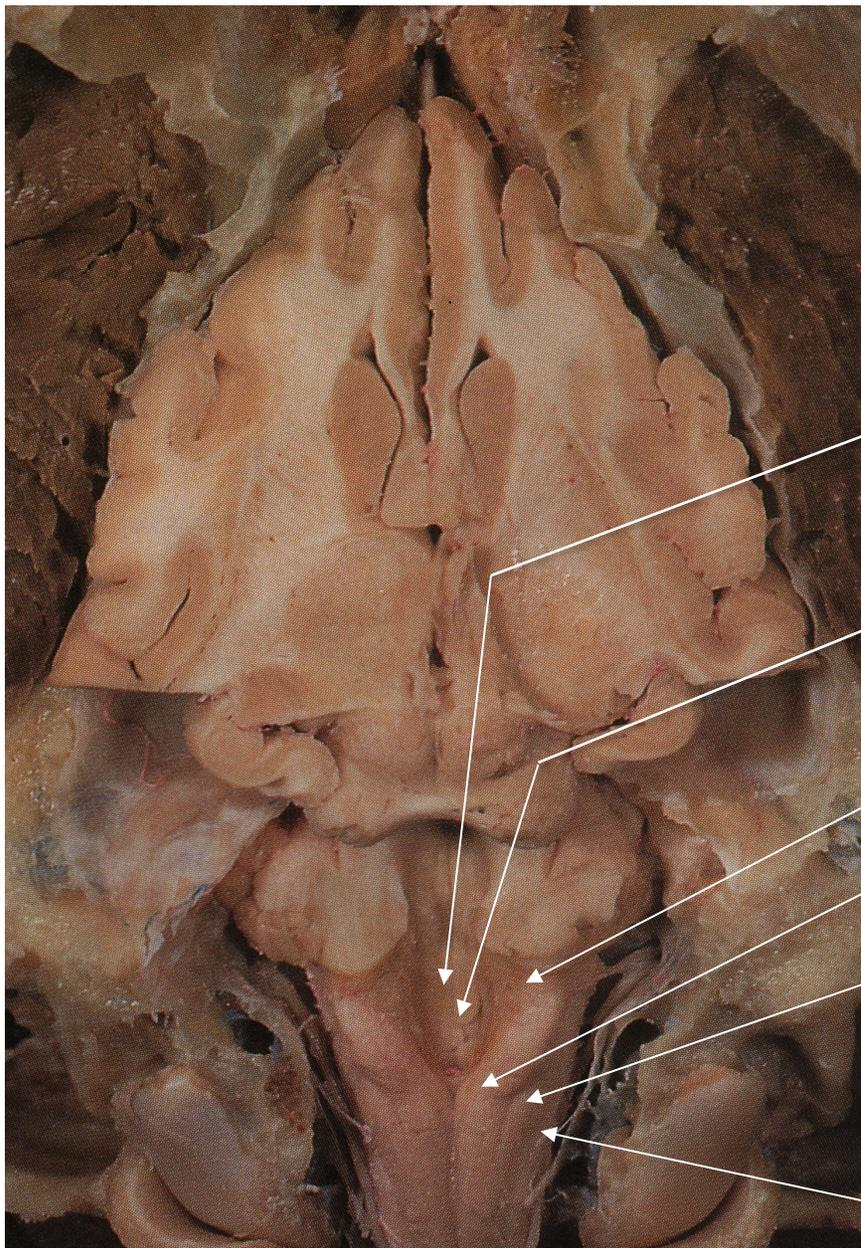

MIELENCÉFALO



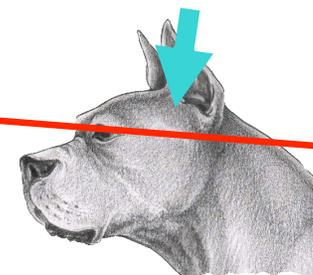

VISTA DORSAL

Piso del cuarto ventrículo,
mitad caudal (fosa romboídea)

Núcleo parasimpático
del n X

Pedúnculo cerebeloso caudal

Fascículo y tubérculo (núcleo) gracilis

Fascículo y tubérculo (núcleo) cuneatus

VISTA LATERAL

Tracto y núcleo trigeminal

MIELENCÉFALO

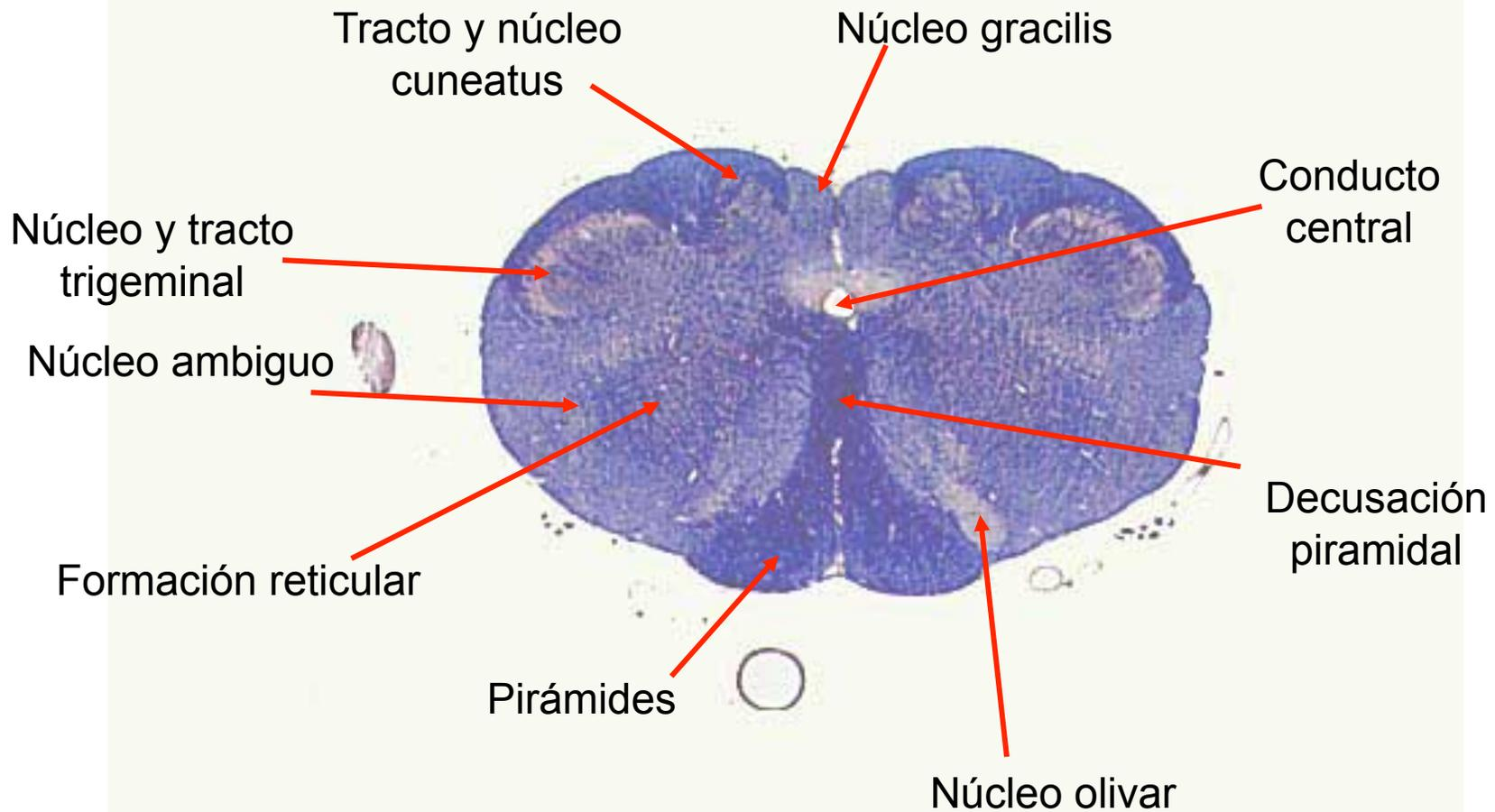

<http://vanat.cvm.umn.edu/brainsect>

MIELENCÉFALO



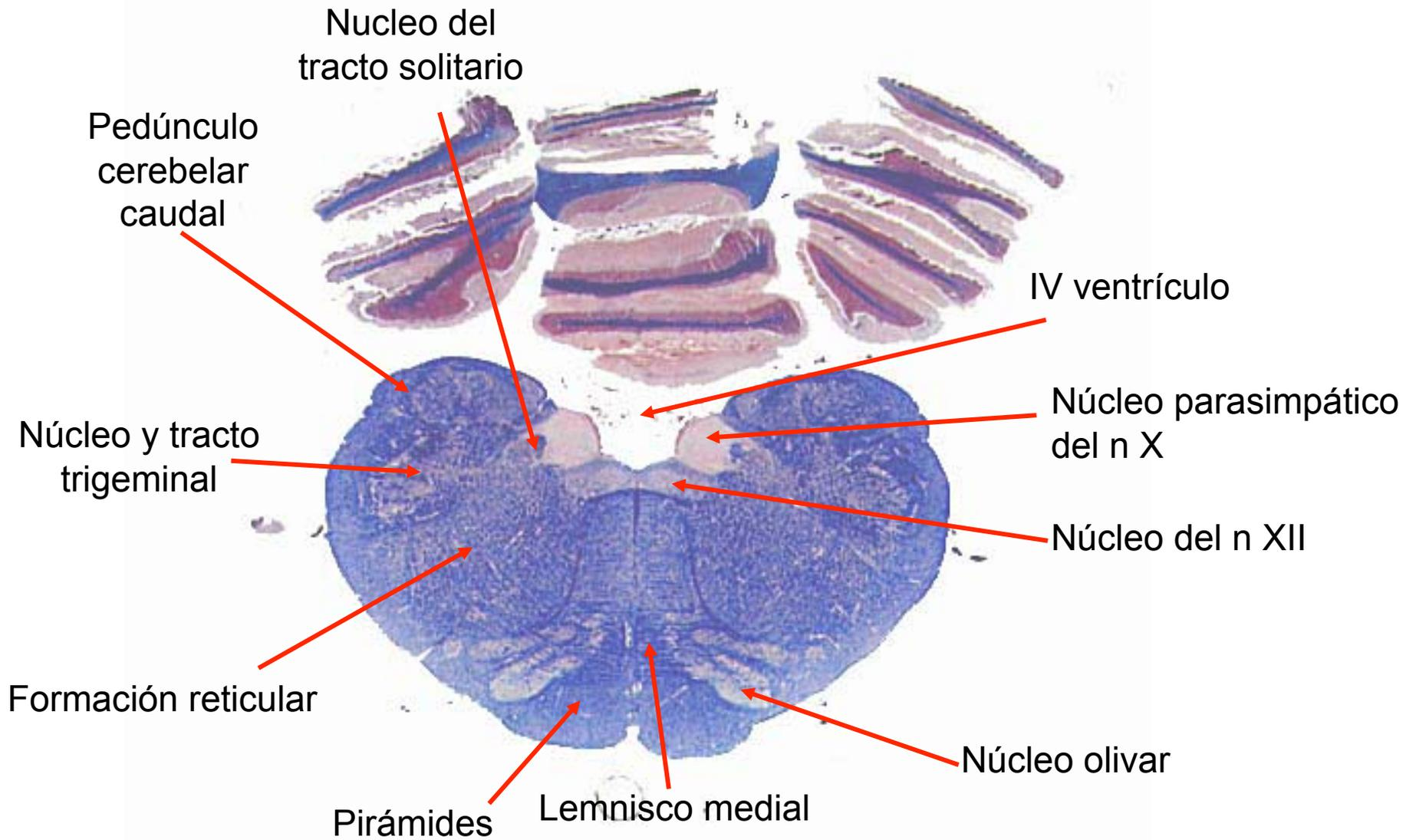

PUENTE





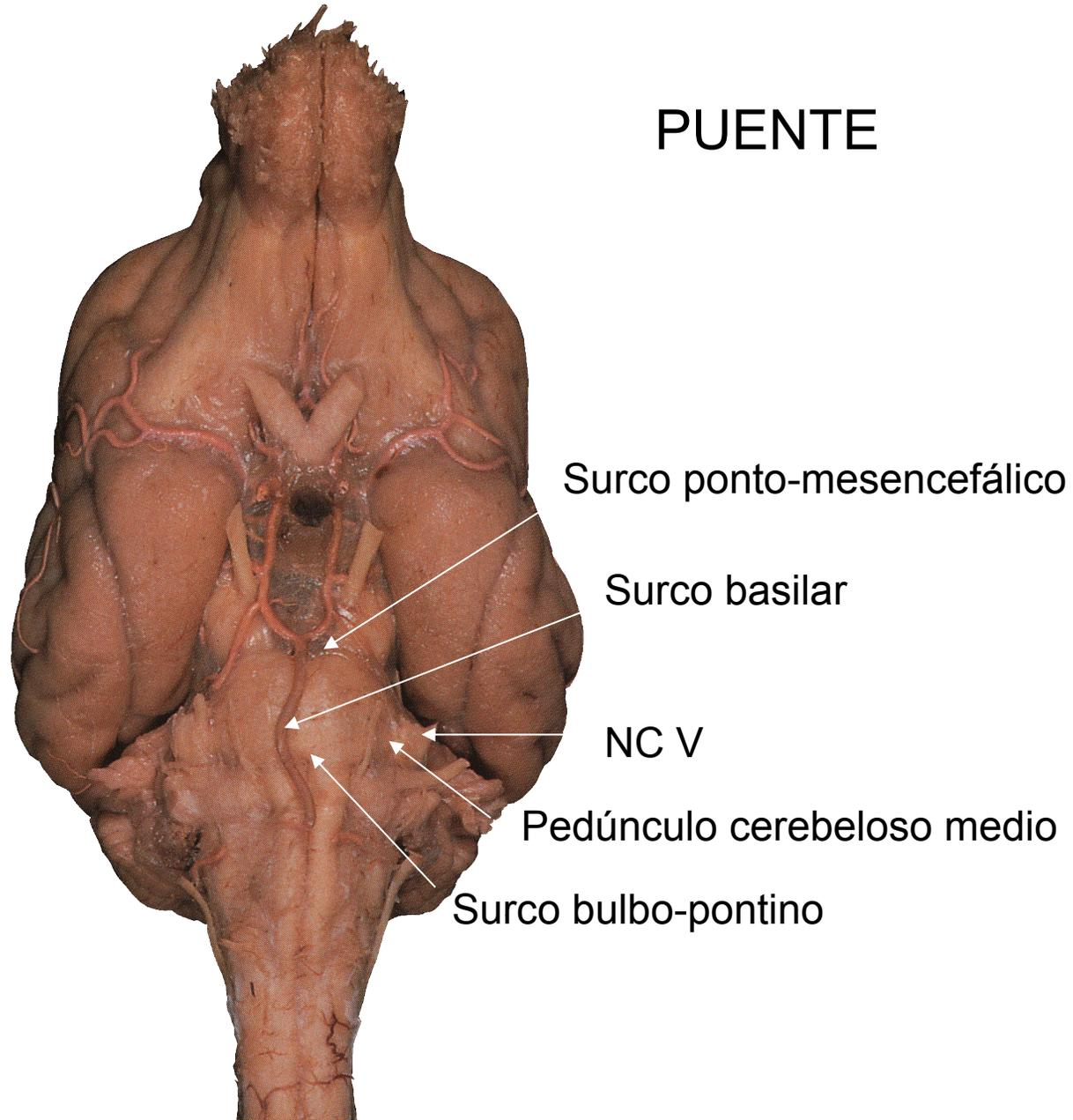

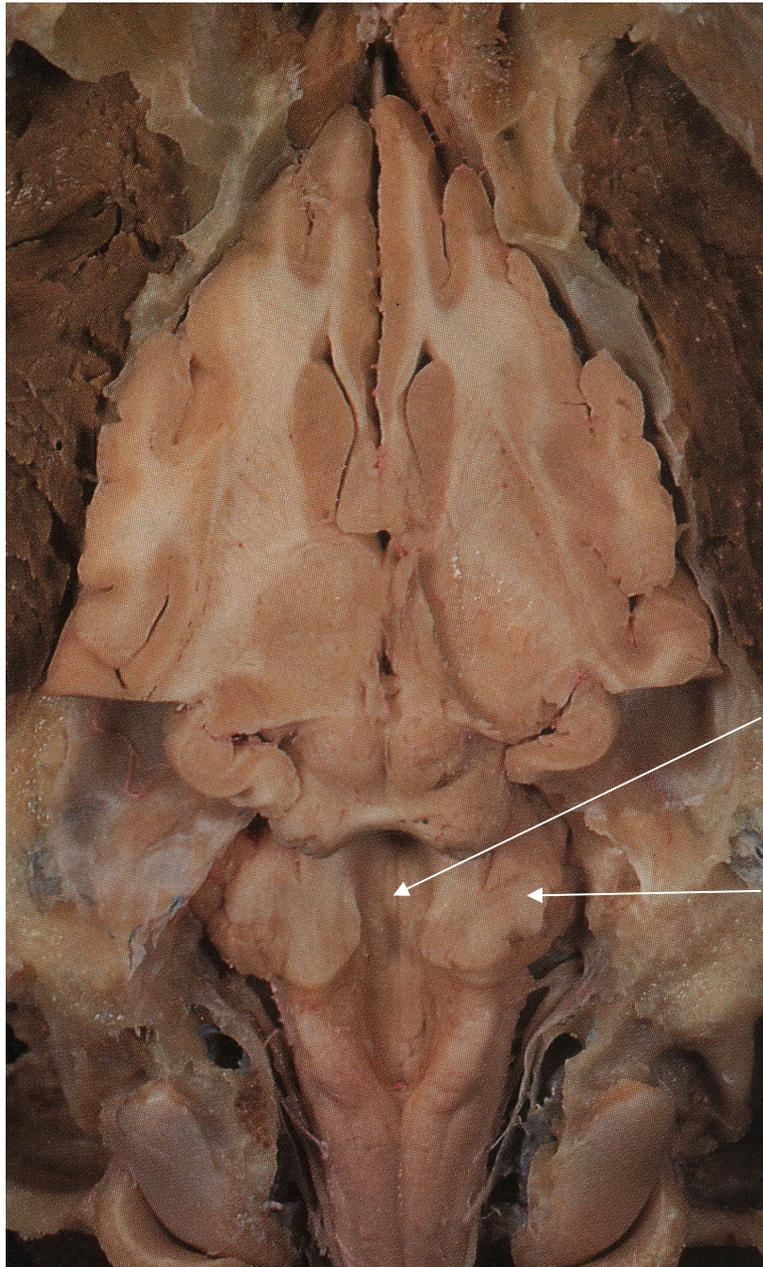

PUENTE

VISTA DORSAL

Piso del cuarto ventrículo,
mitad rostral (fosa romboídea)

Pedúnculo cerebeloso medio

PUENTE





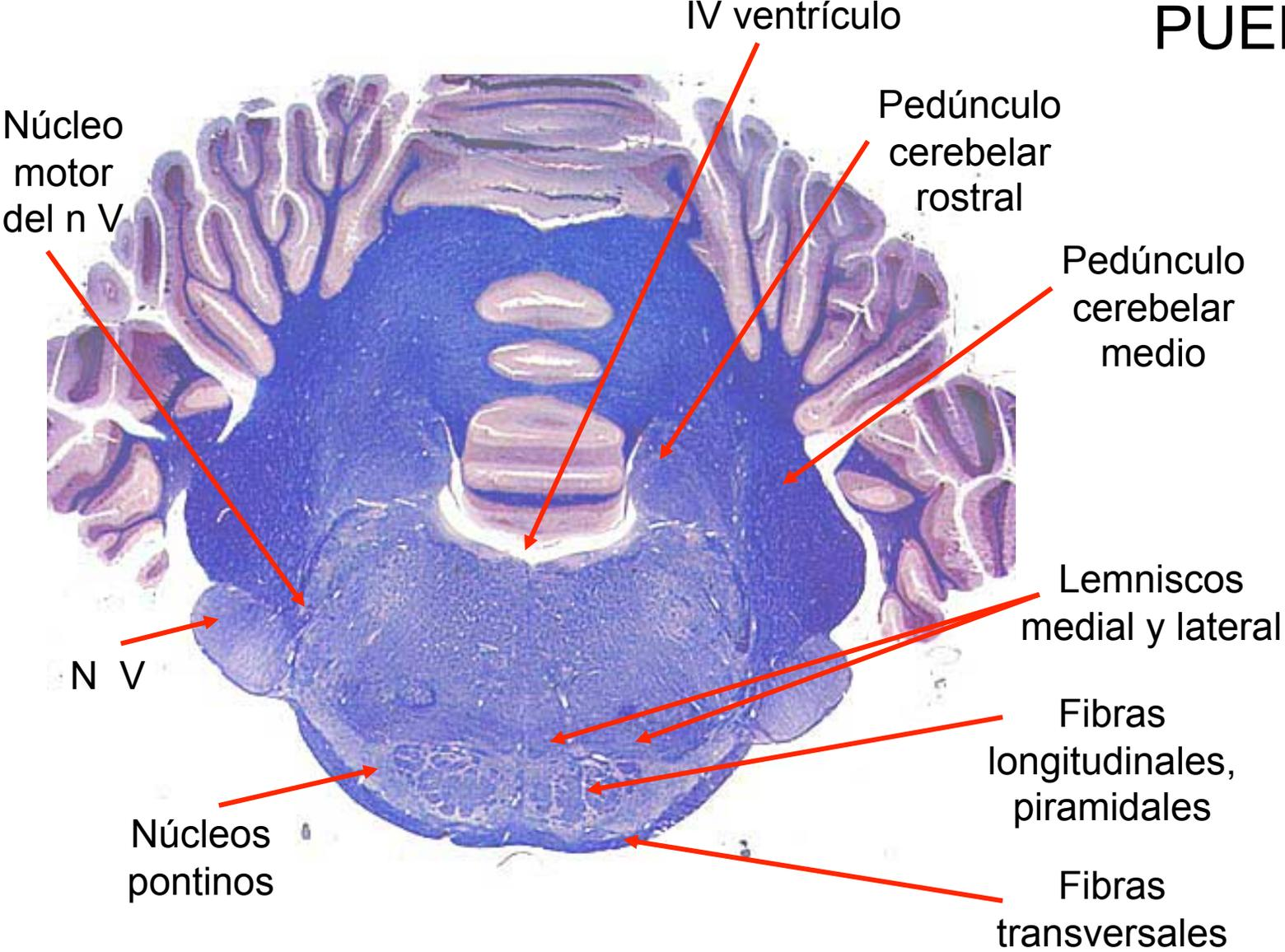

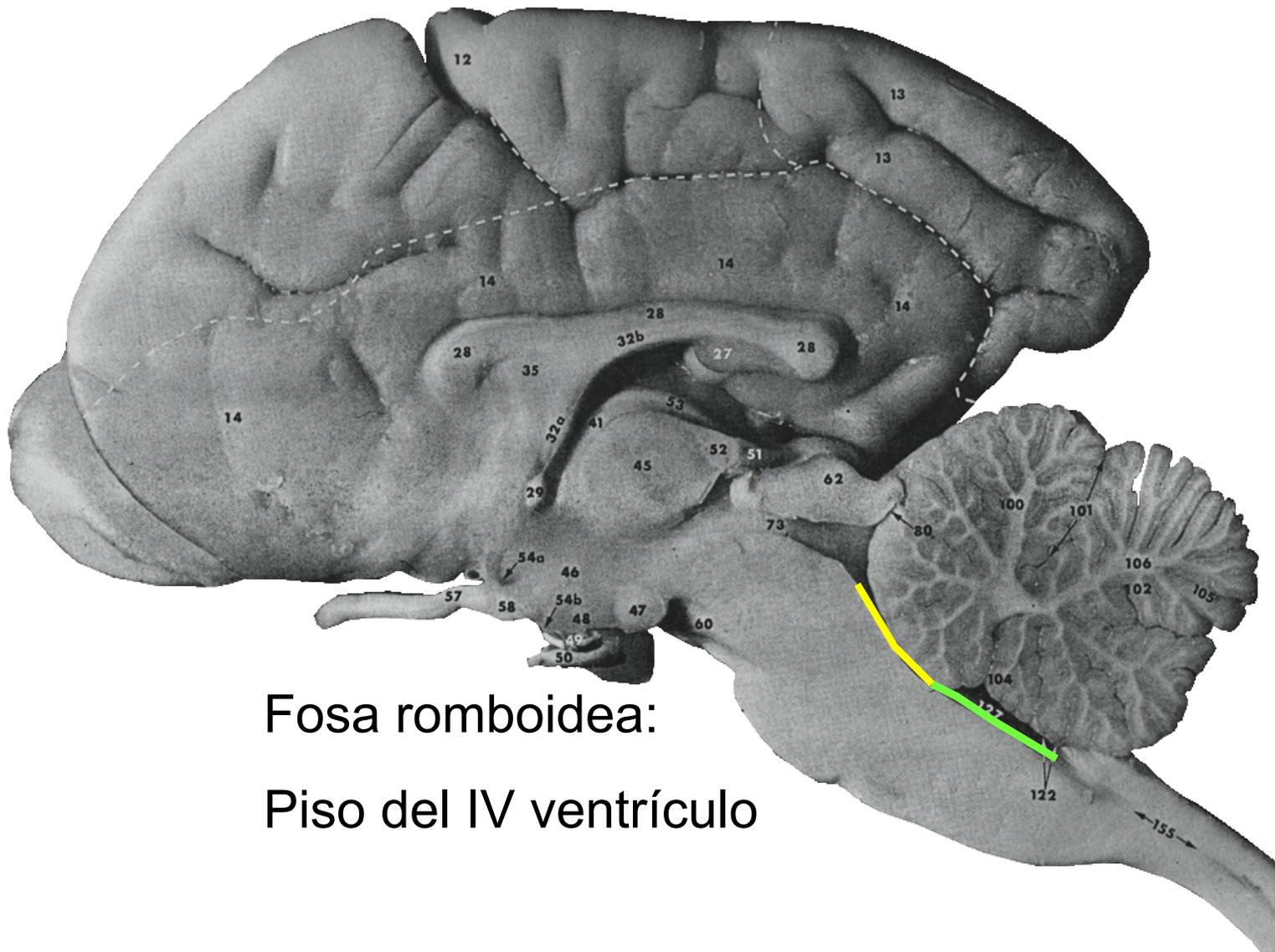

Fosa romboidea:
Piso del IV ventrículo

MESENCEFALO

TECTO
MESENCEFÁLICO

Colículos

PEDÚNCULO CEREBRAL
Tegmento

Crus cerebral

ACUEDUCTO
MESENCEFÁLICO



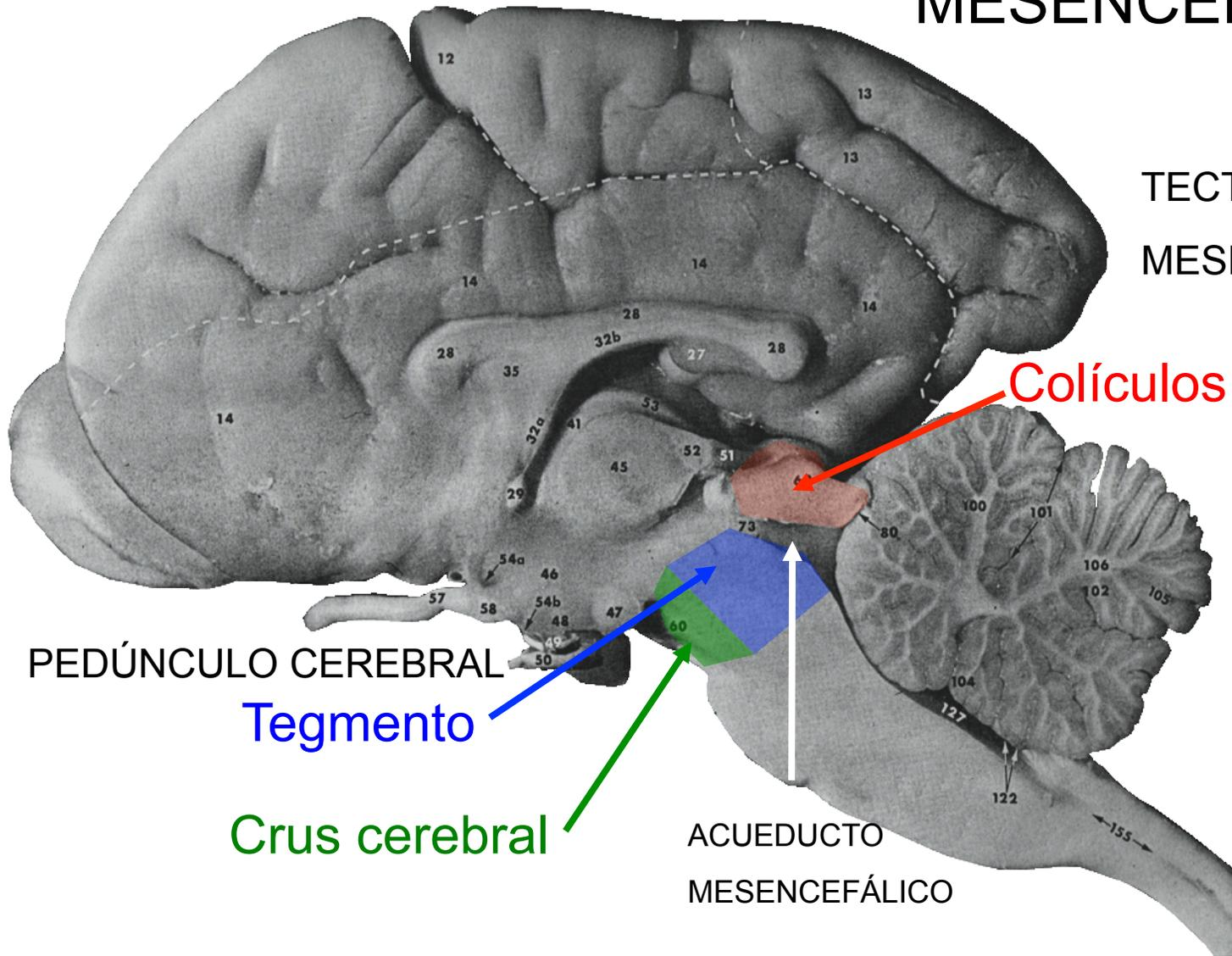

Mesencéfalo, “cerebro medio”



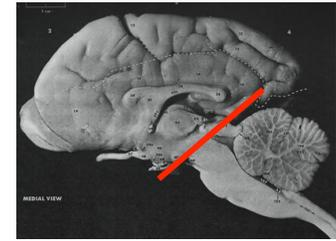

- Tecto
- Colículos rostrales -
- Colículos caudales -
- Pedúnculos cerebelosos rostrales
- **Acueducto mesencefálico**
- **Pedúnculo mesencefálico**
- Tegmento:
 - núcleo rojo
 - sustancia negra
- Crus cerebral , pie:
- fosa interpeduncular



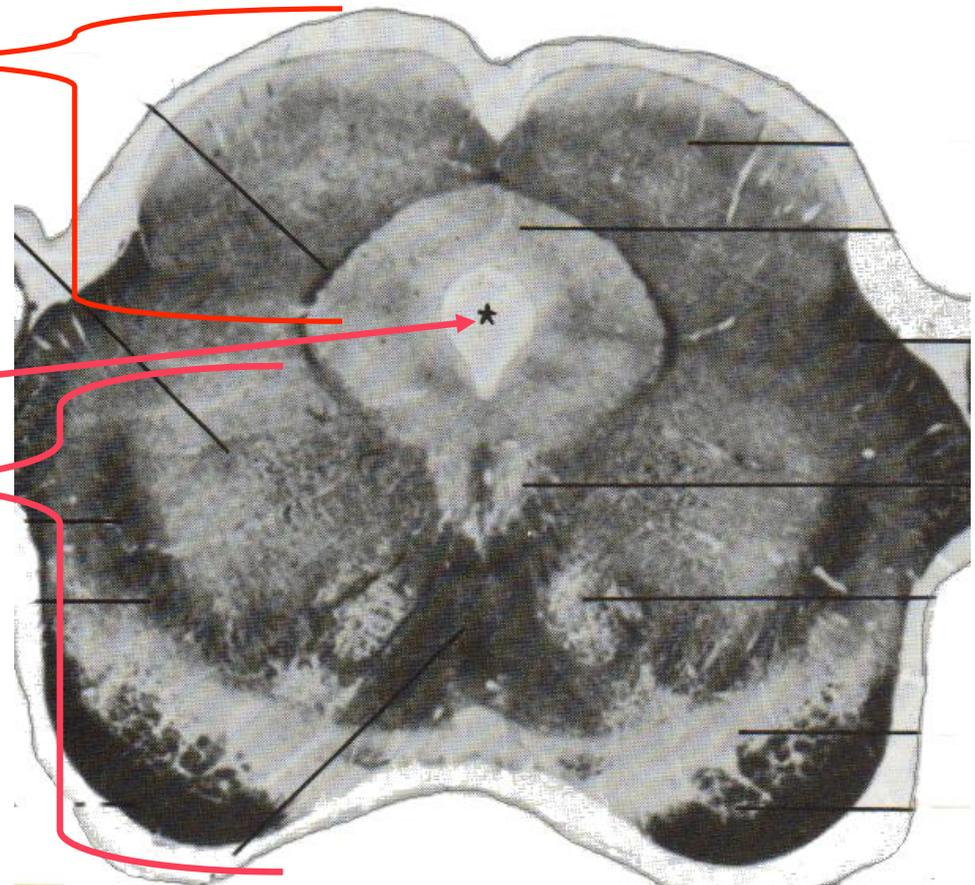

MESENCEFALO

TECTO

Brazo de los colículos rostrales

Colículos rostrales

Brazo de los colículos caudales

Colículos caudales

Pedúnculo
cerebeloso rostral



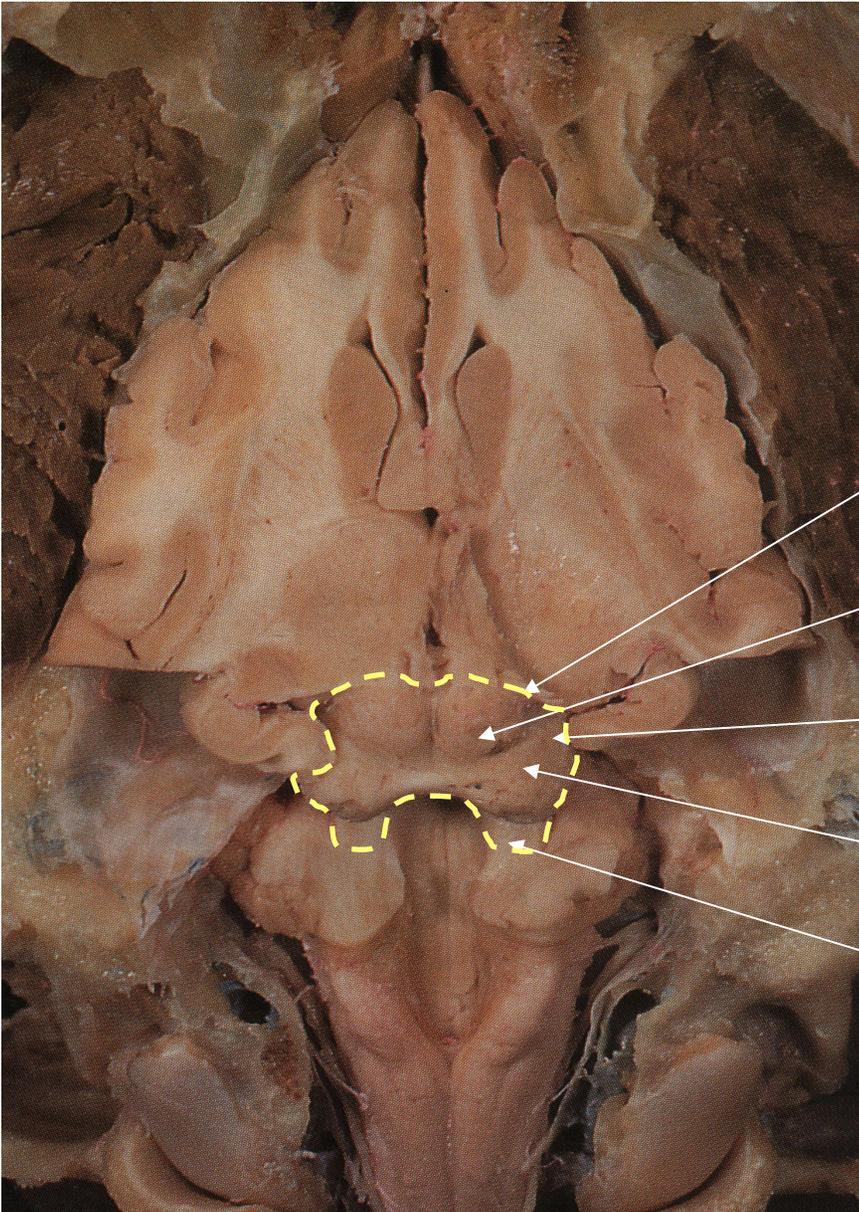

MESENCEFALO

Vista ventral

PEDUNCULO



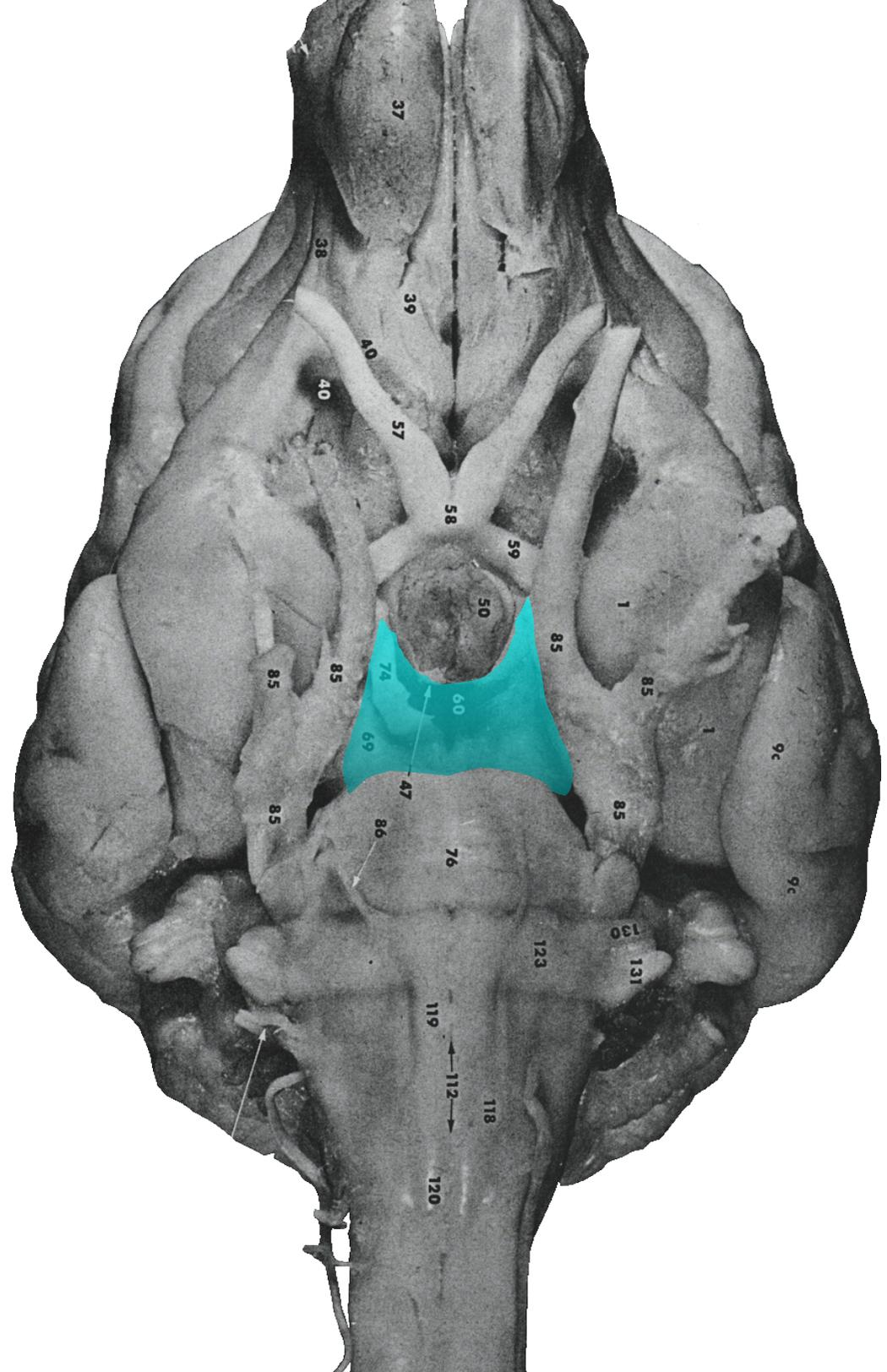

MESENCEFALO



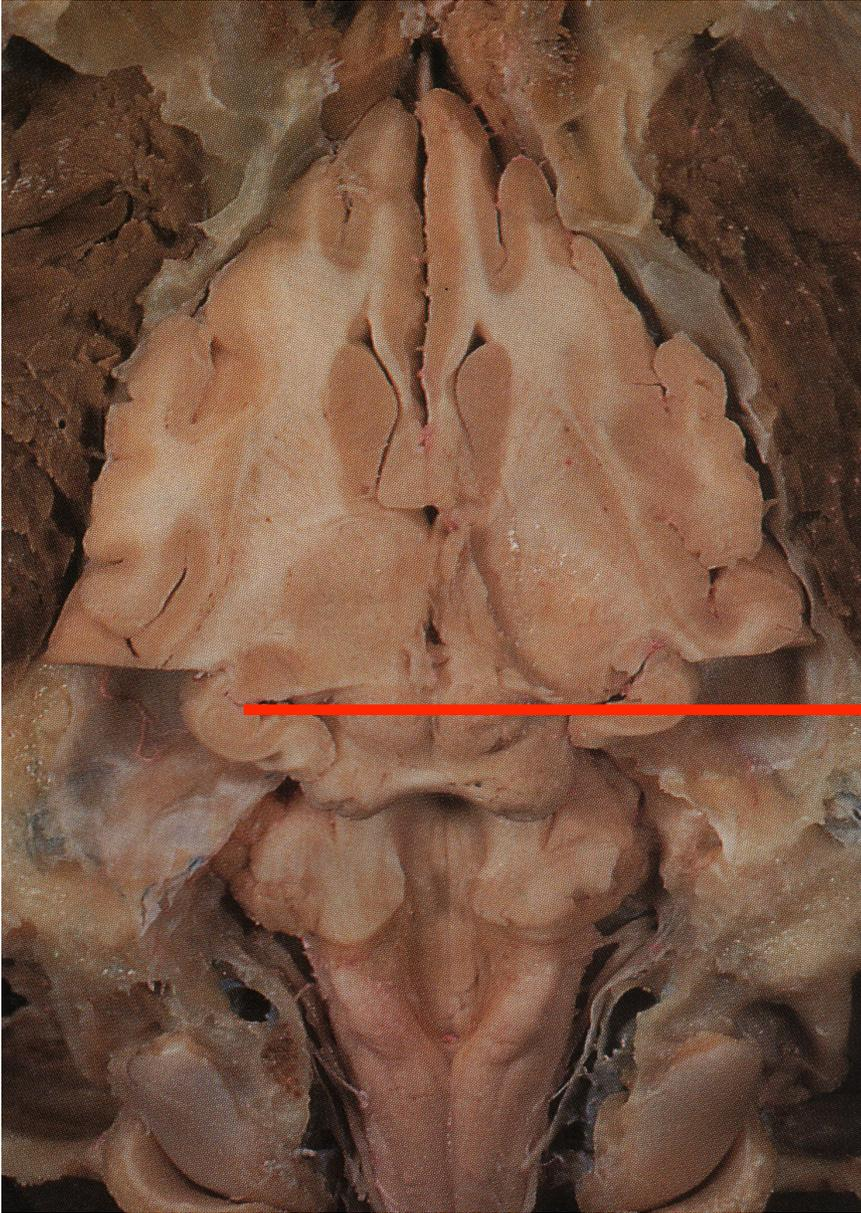

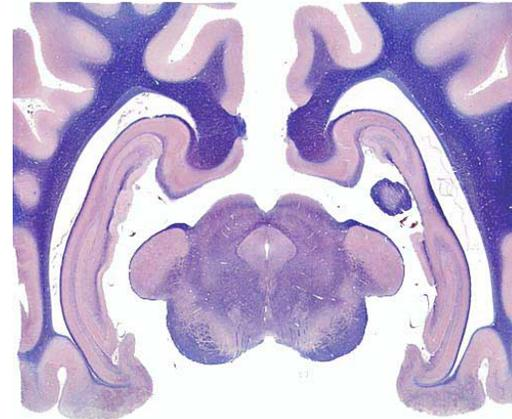

Diencéfalo



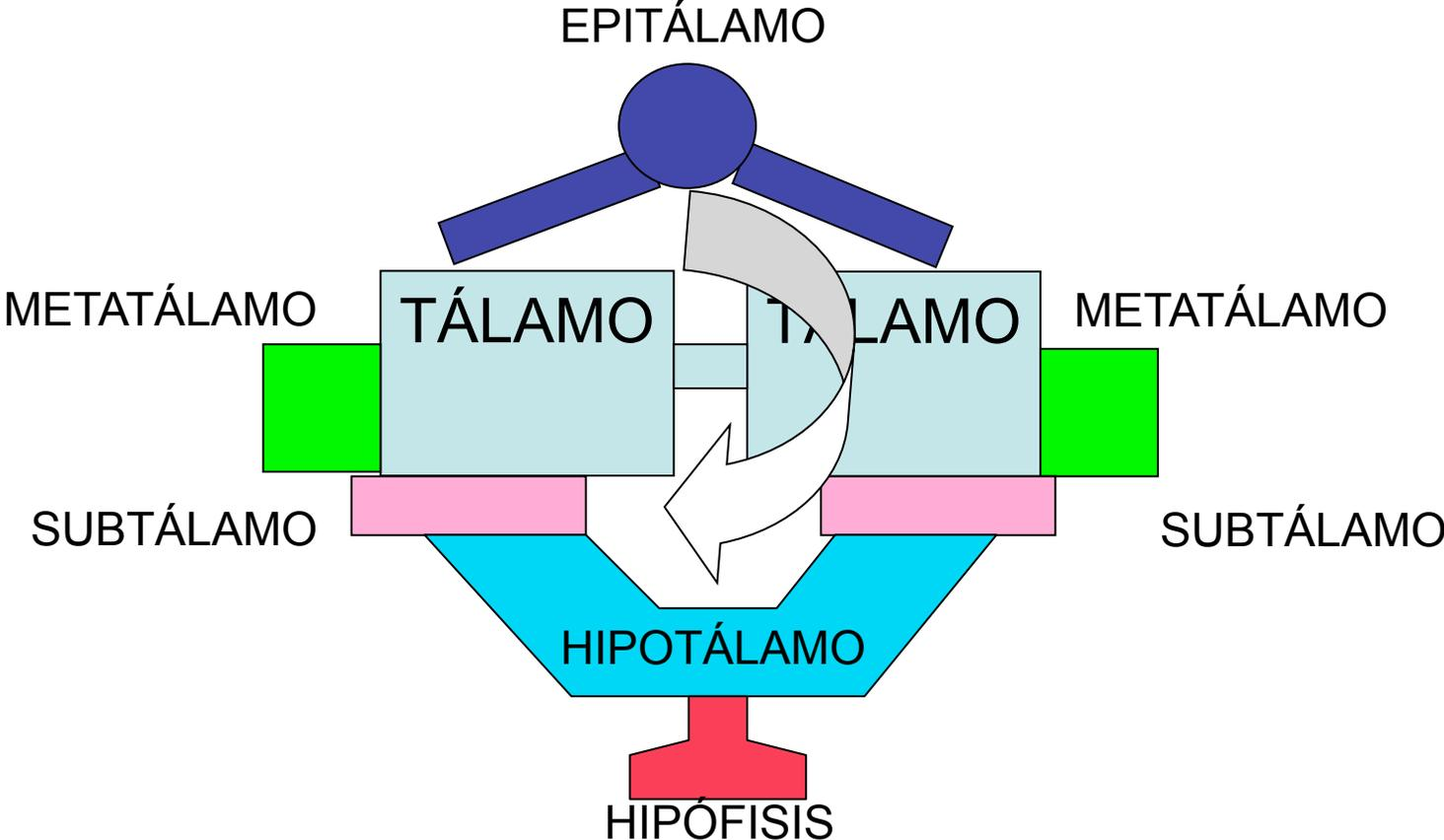

DIENCEFALO



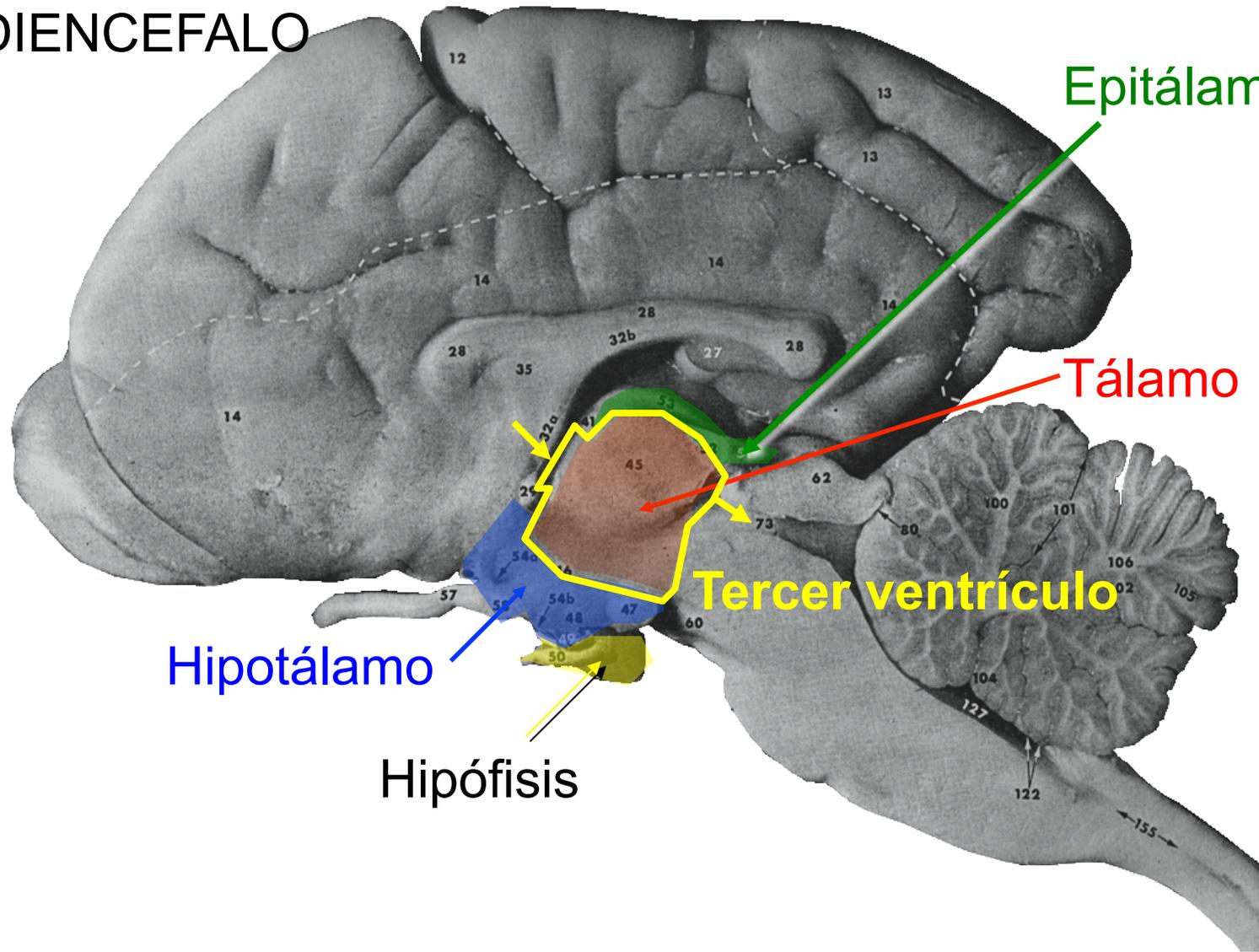

Epitálamo

Tálamo

Tercer ventrículo

Hipotálamo

Hipófisis

DIENCEFALO



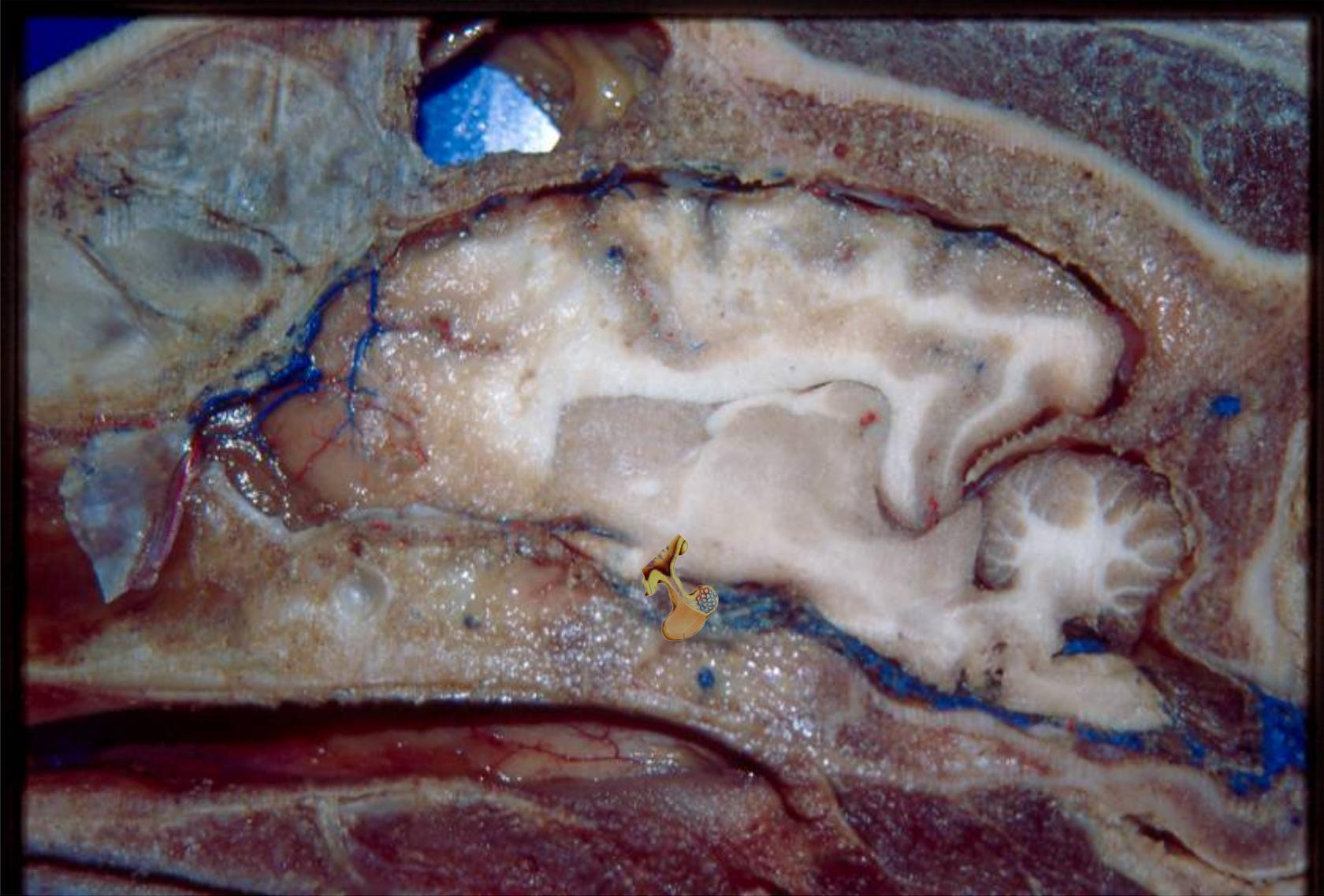

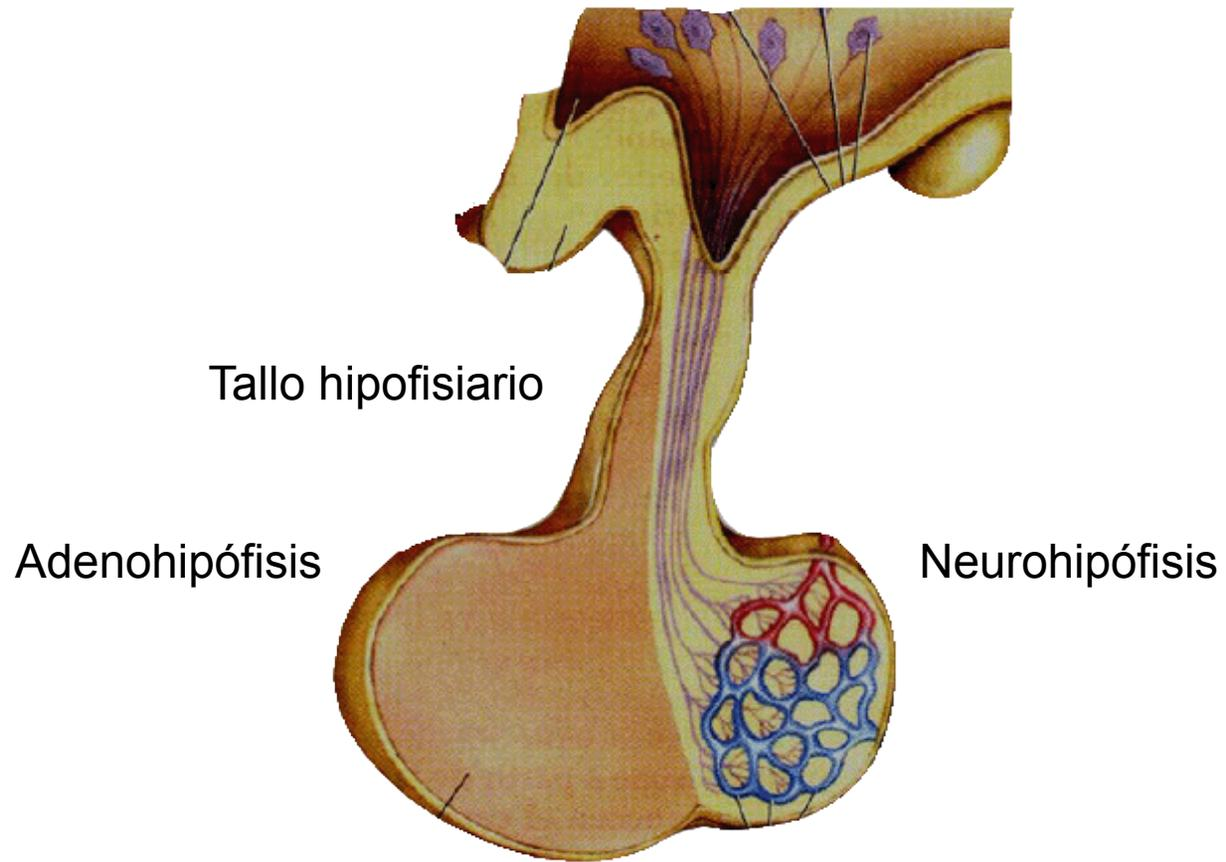

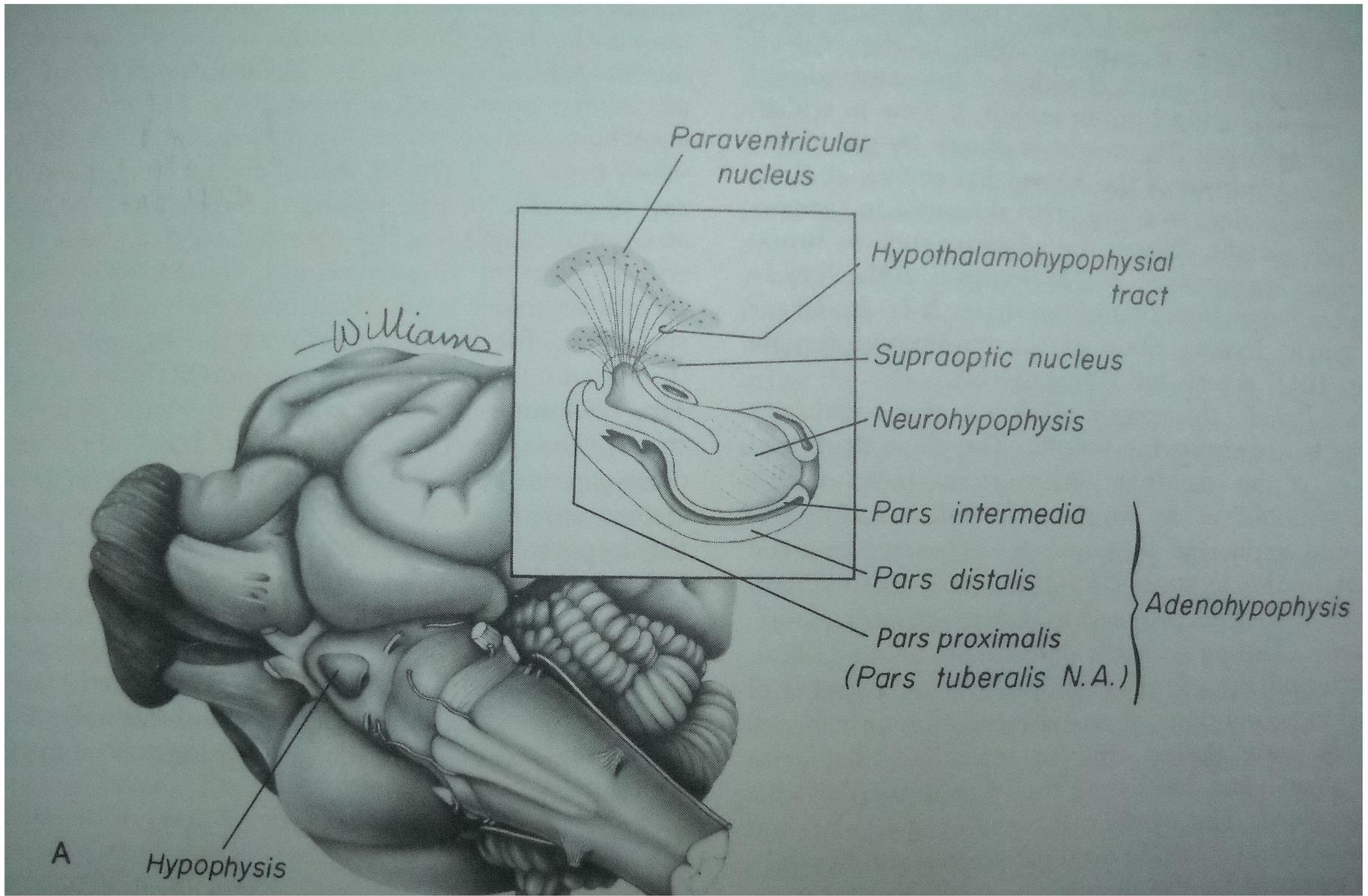

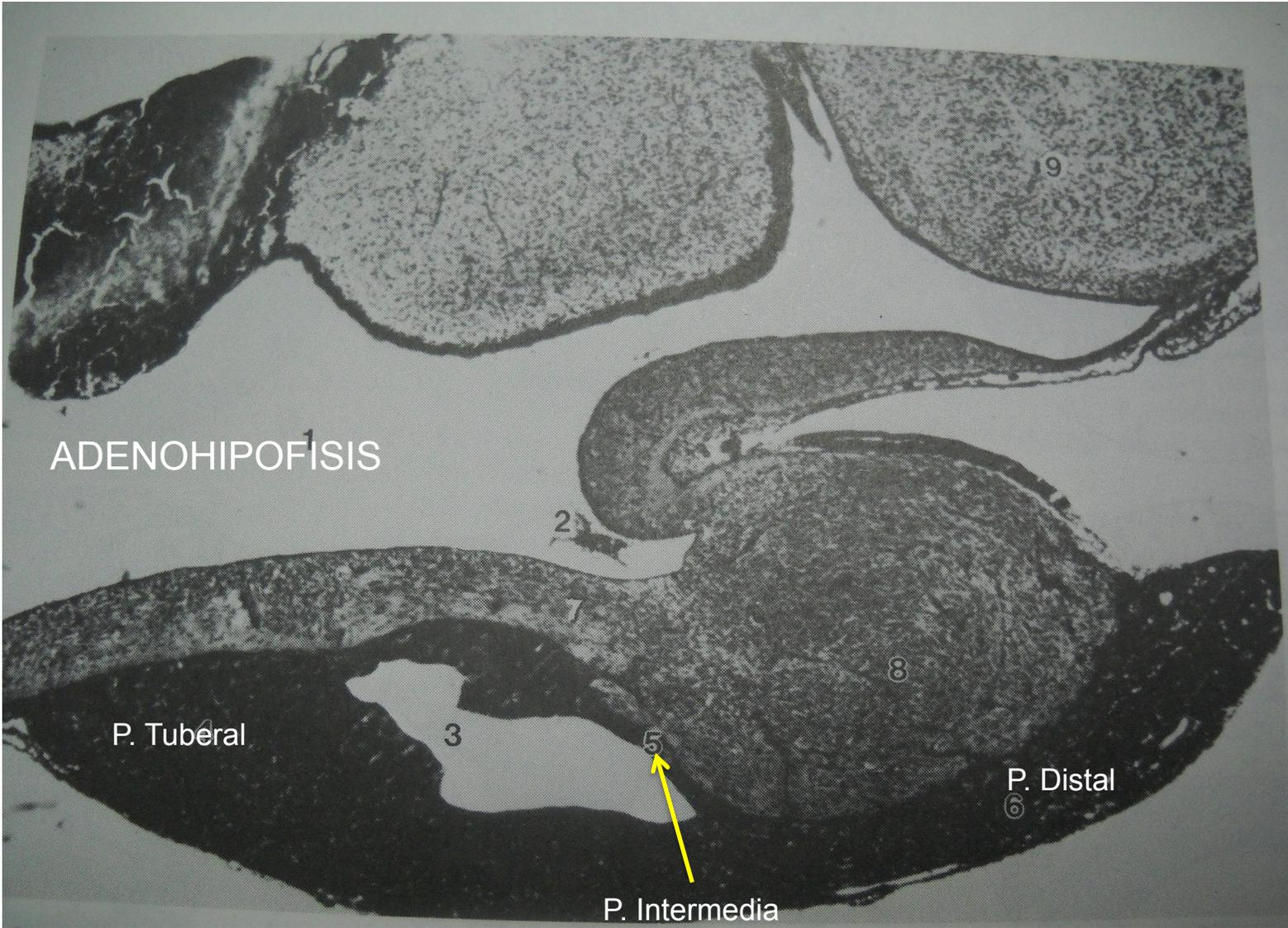

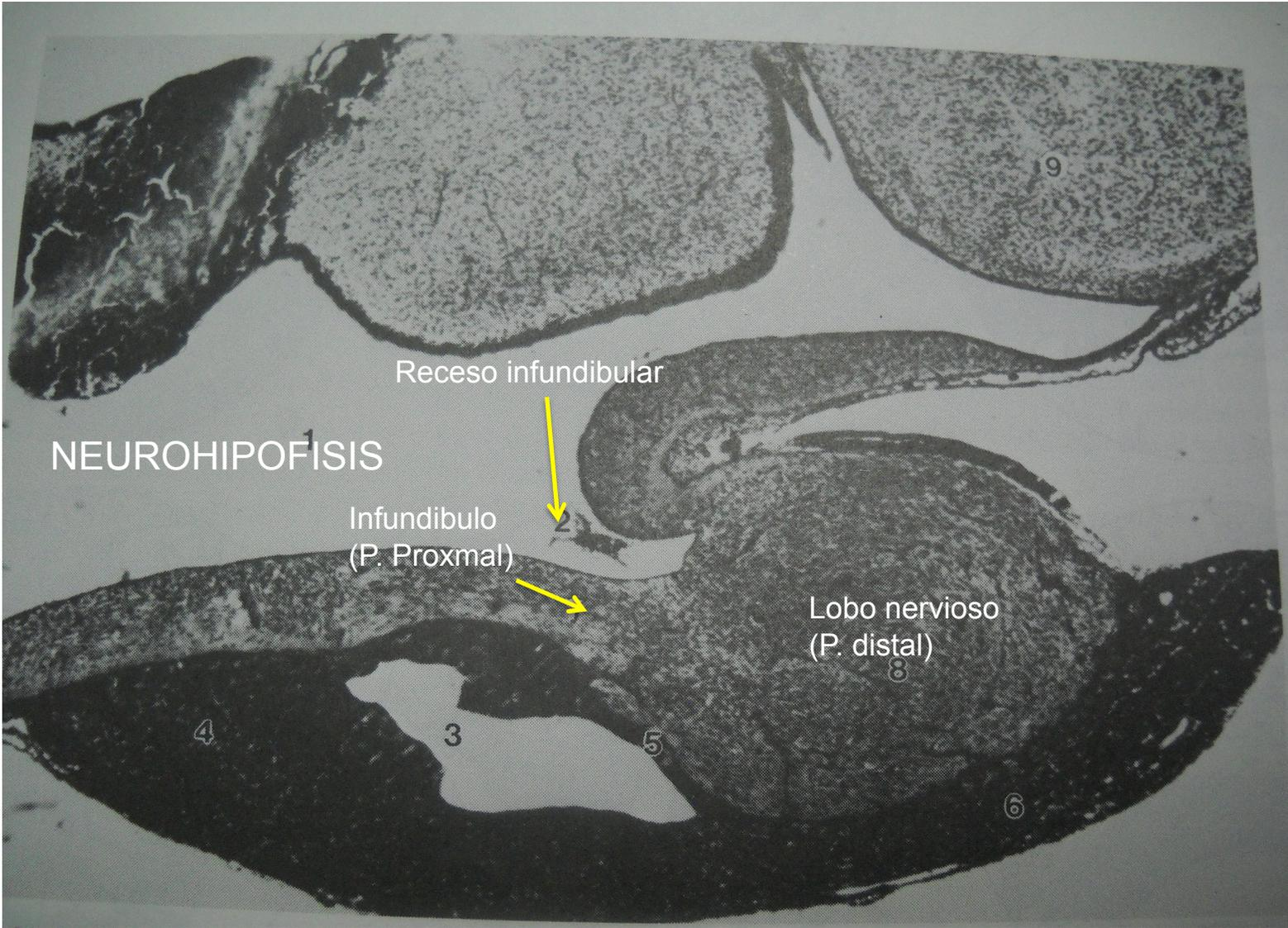

Cerebelo





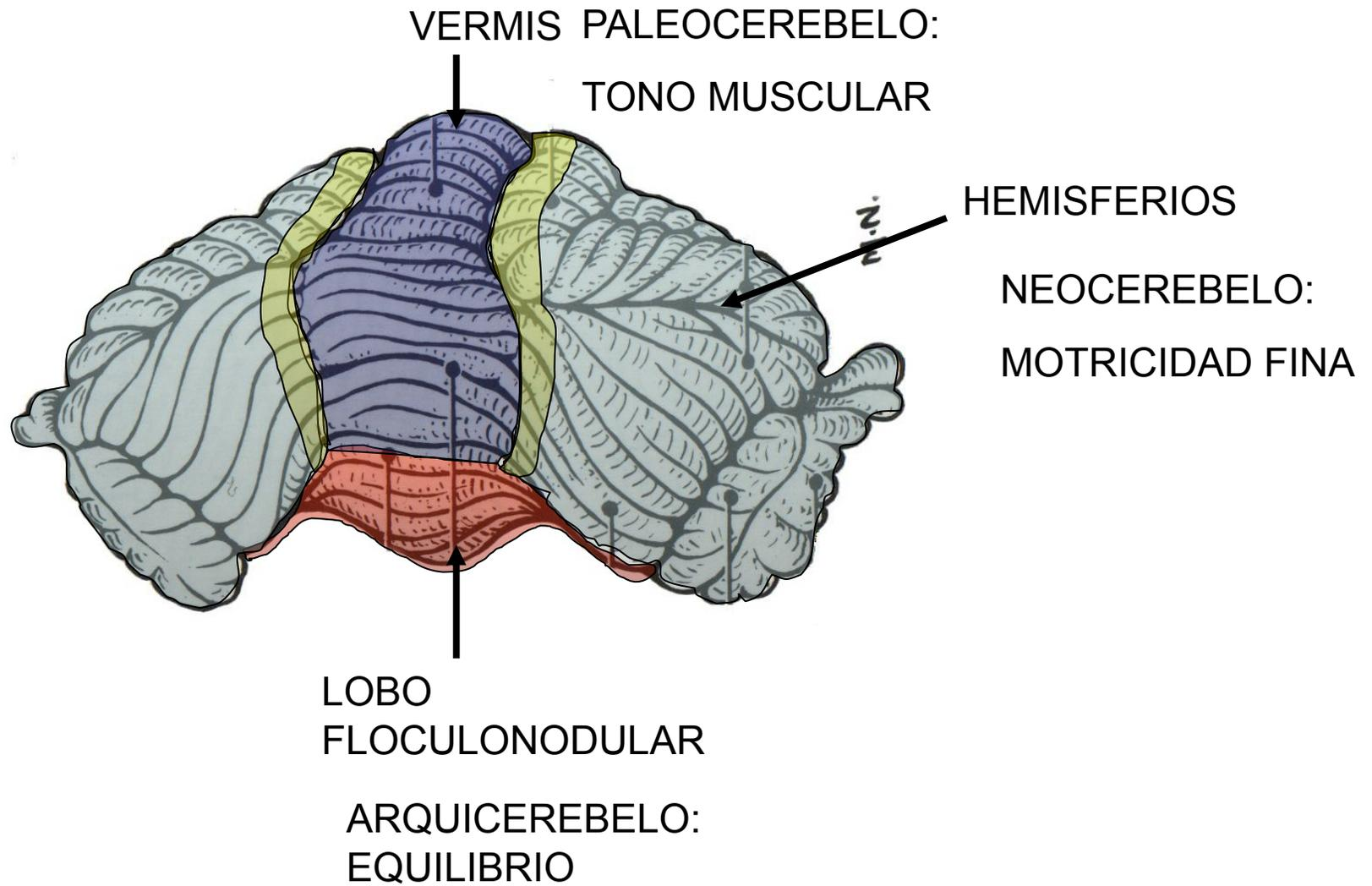

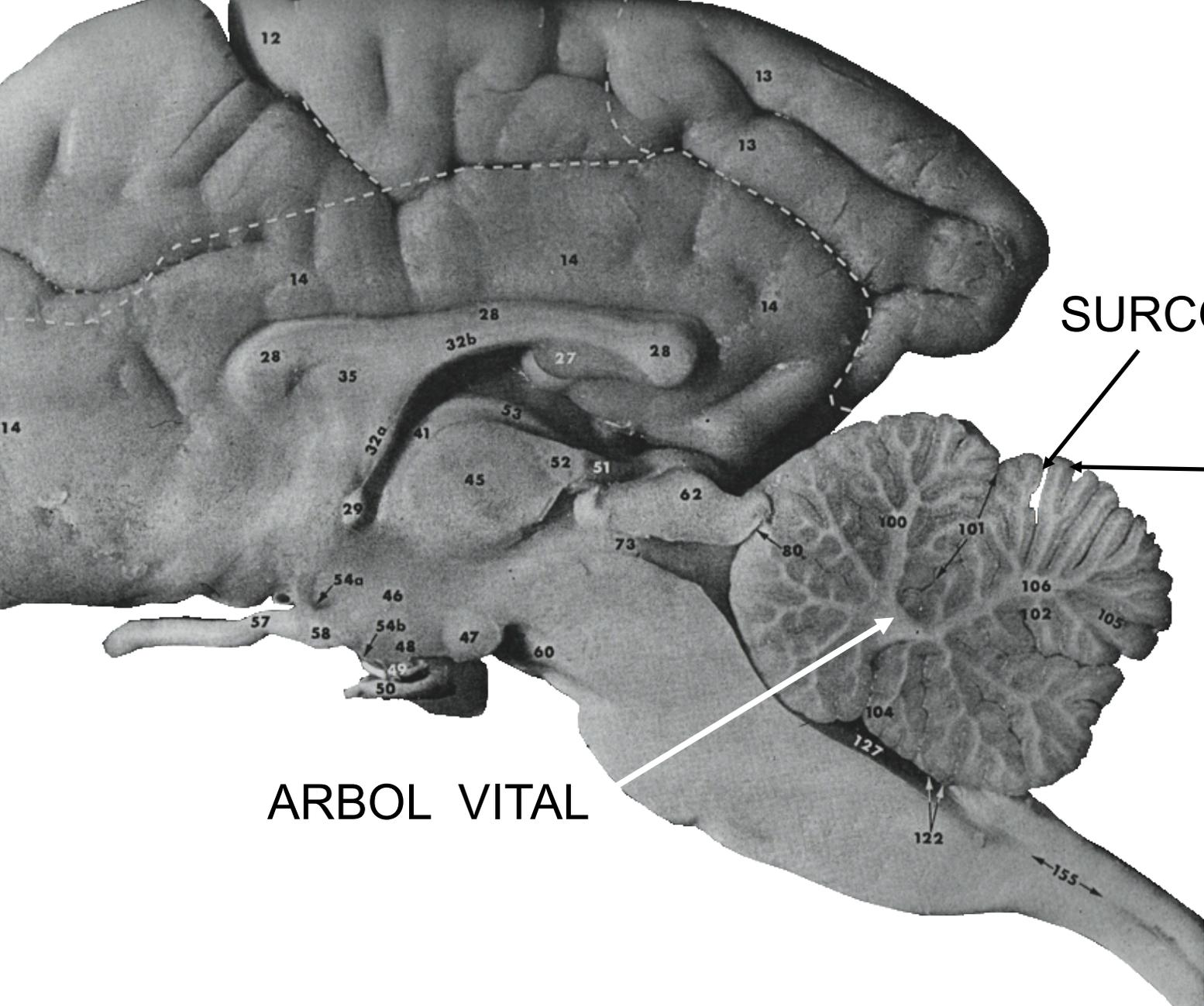

SURCOS

FOLIAS

ARBOL VITAL

155

Cerebello

- Corteza: 3 estratos celulares
- Médula: Fibras (árbol vital) , núcleos

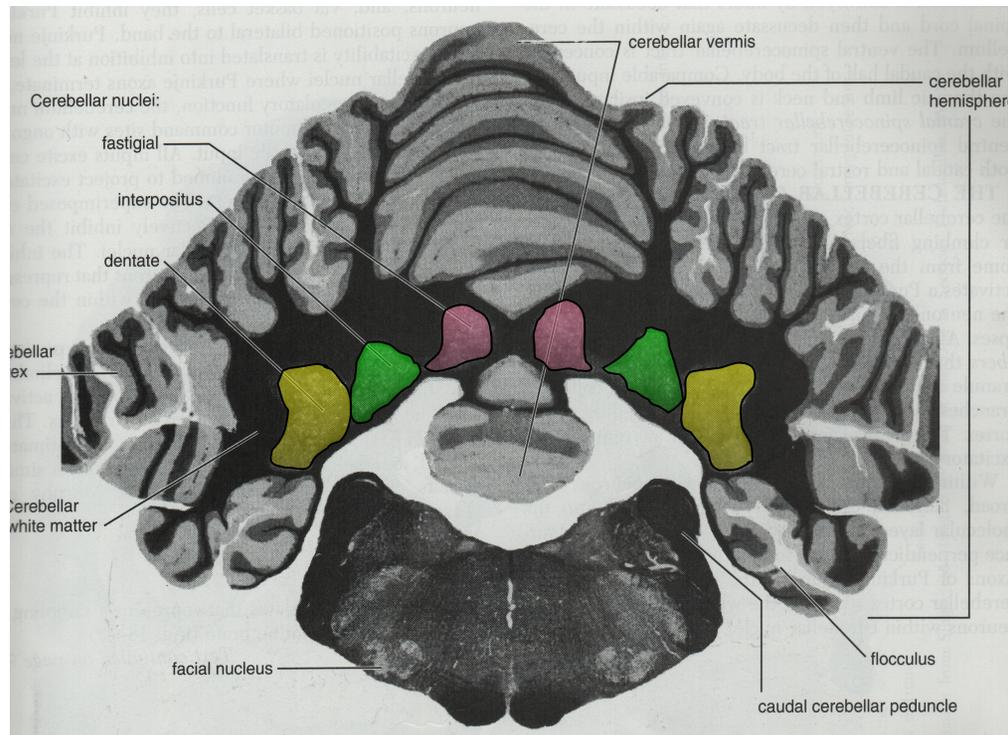

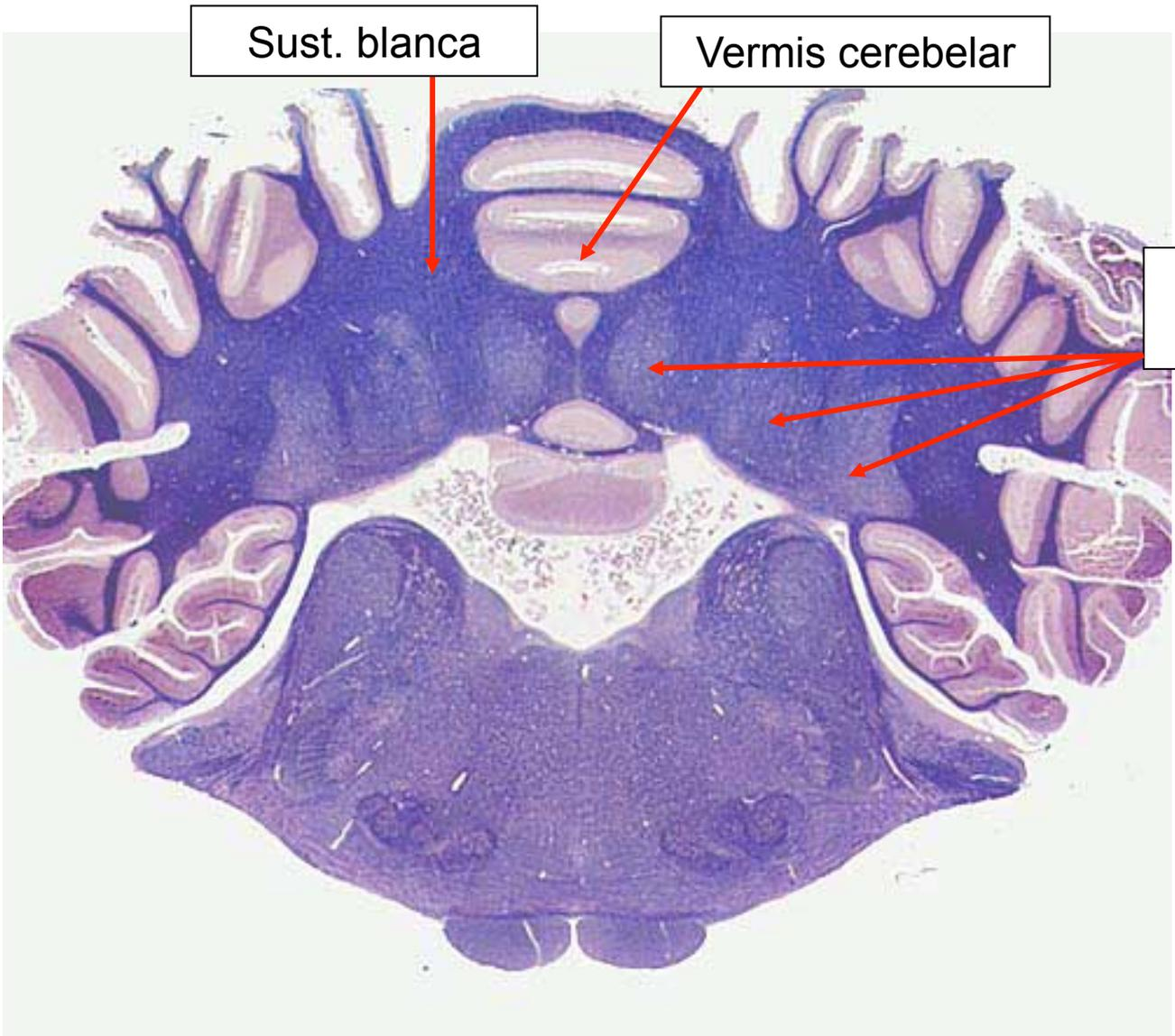

Sust. blanca

Vermis cerebelar

Núcleos cerebelares



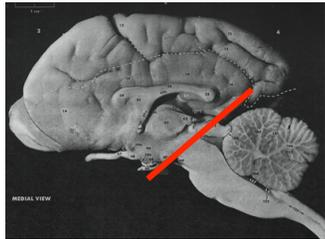

Telencéfalo Cerebro

Hemisferios

I- Fibras

II- Cuerpo estriado

III- Corteza

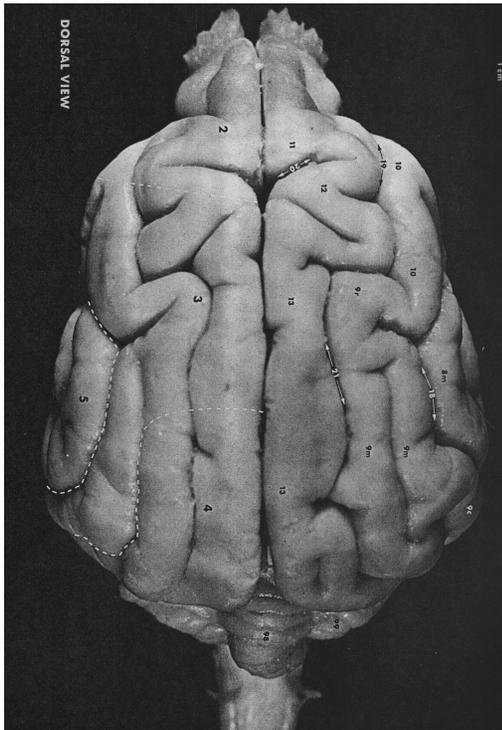

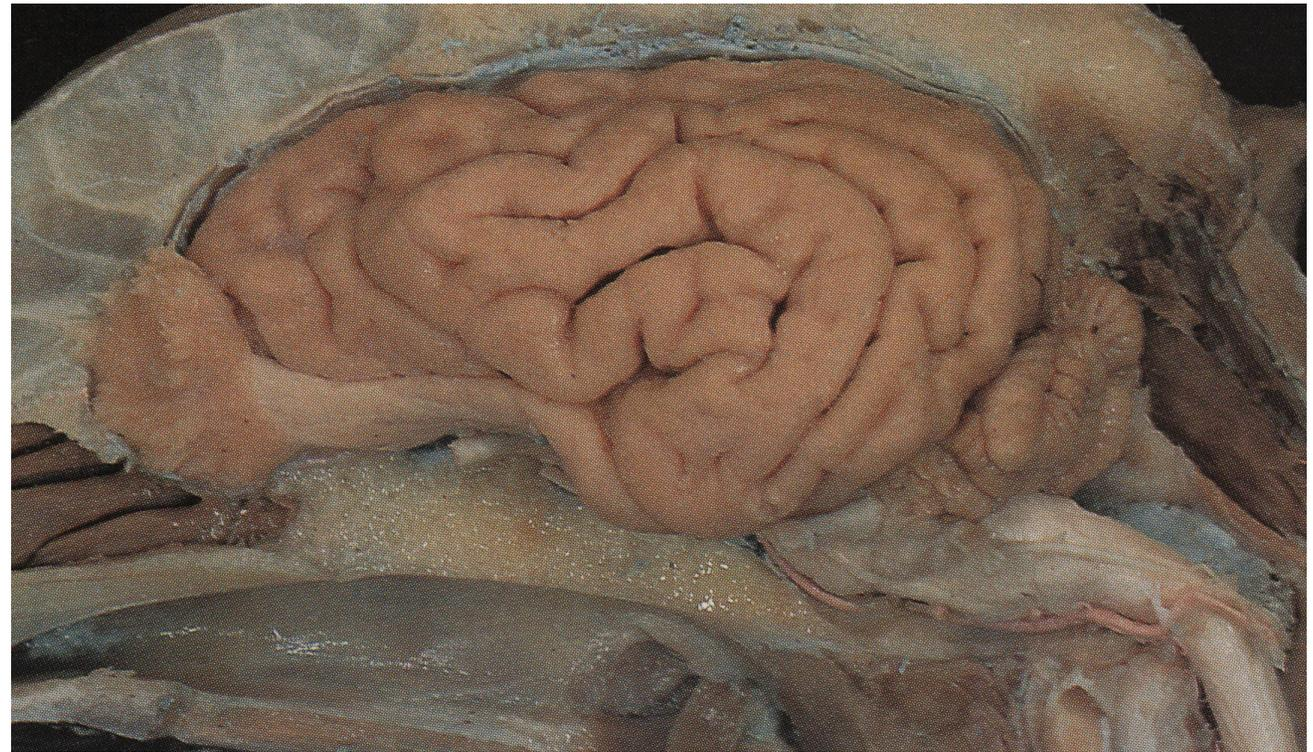

Telencéfalo Cerebro

I- Fibras

- Asociación
- Proyección
- Comisurales

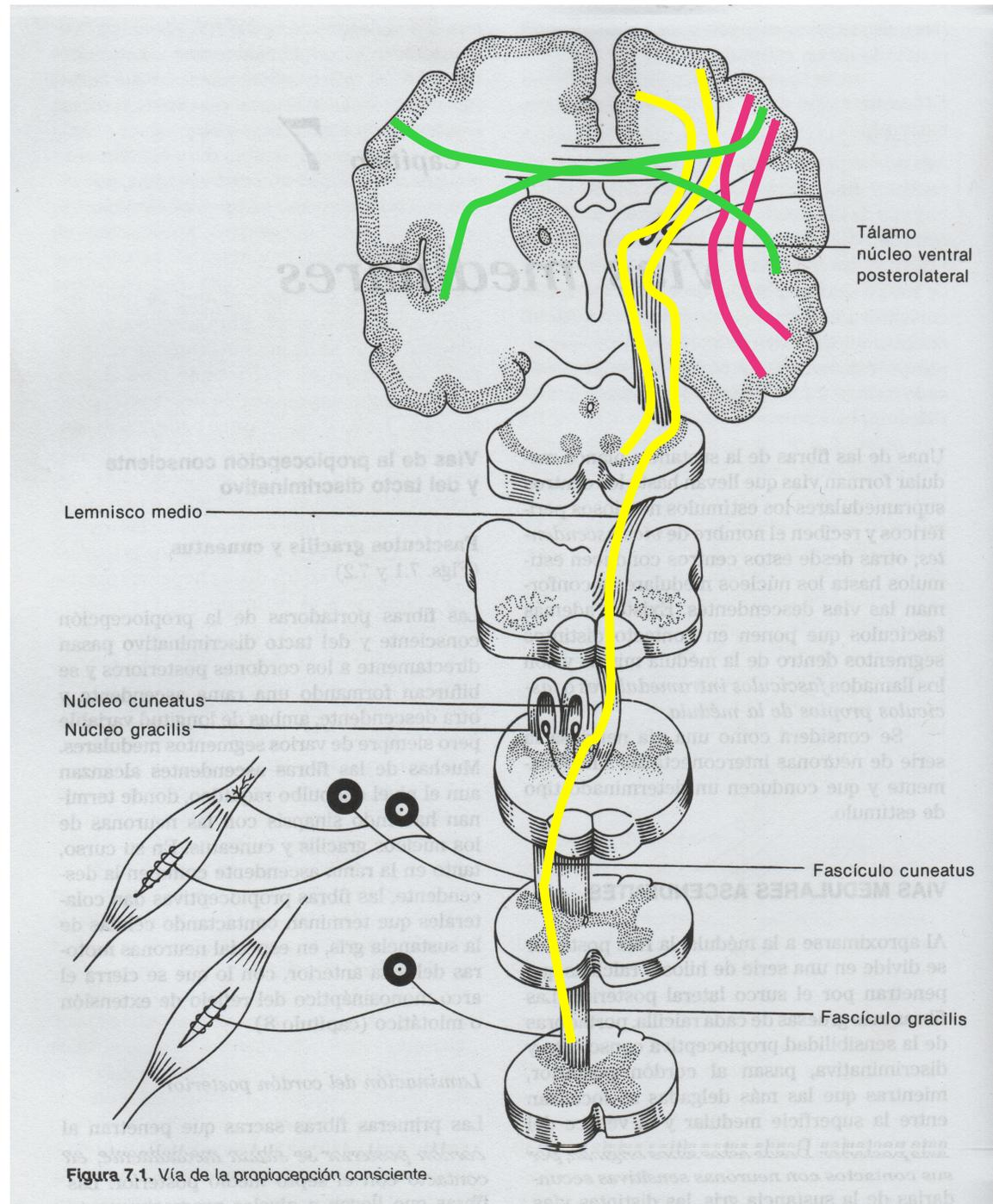

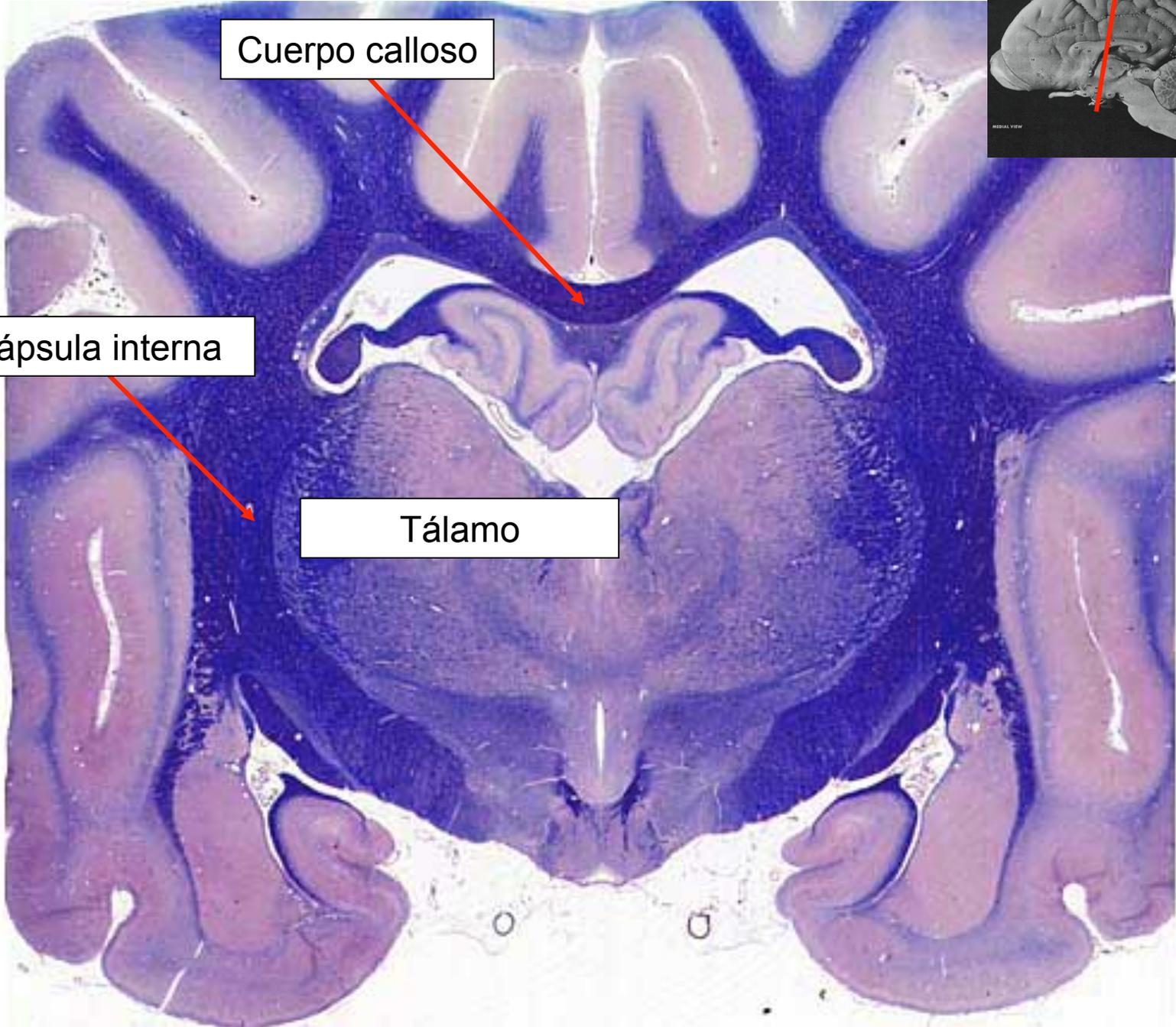

Cuerpo calloso

Cápsula interna

Tálamo





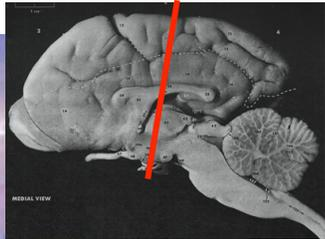

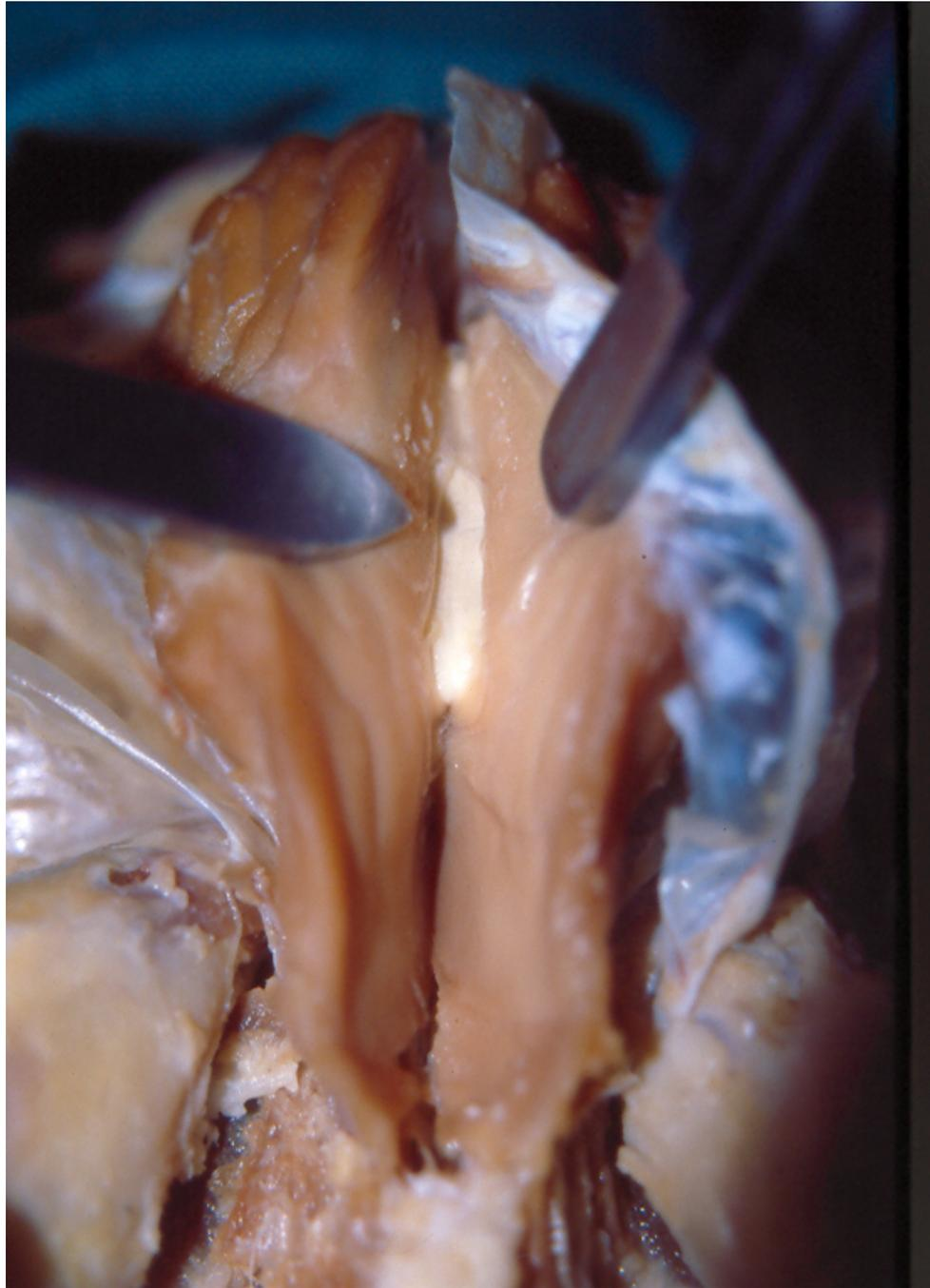

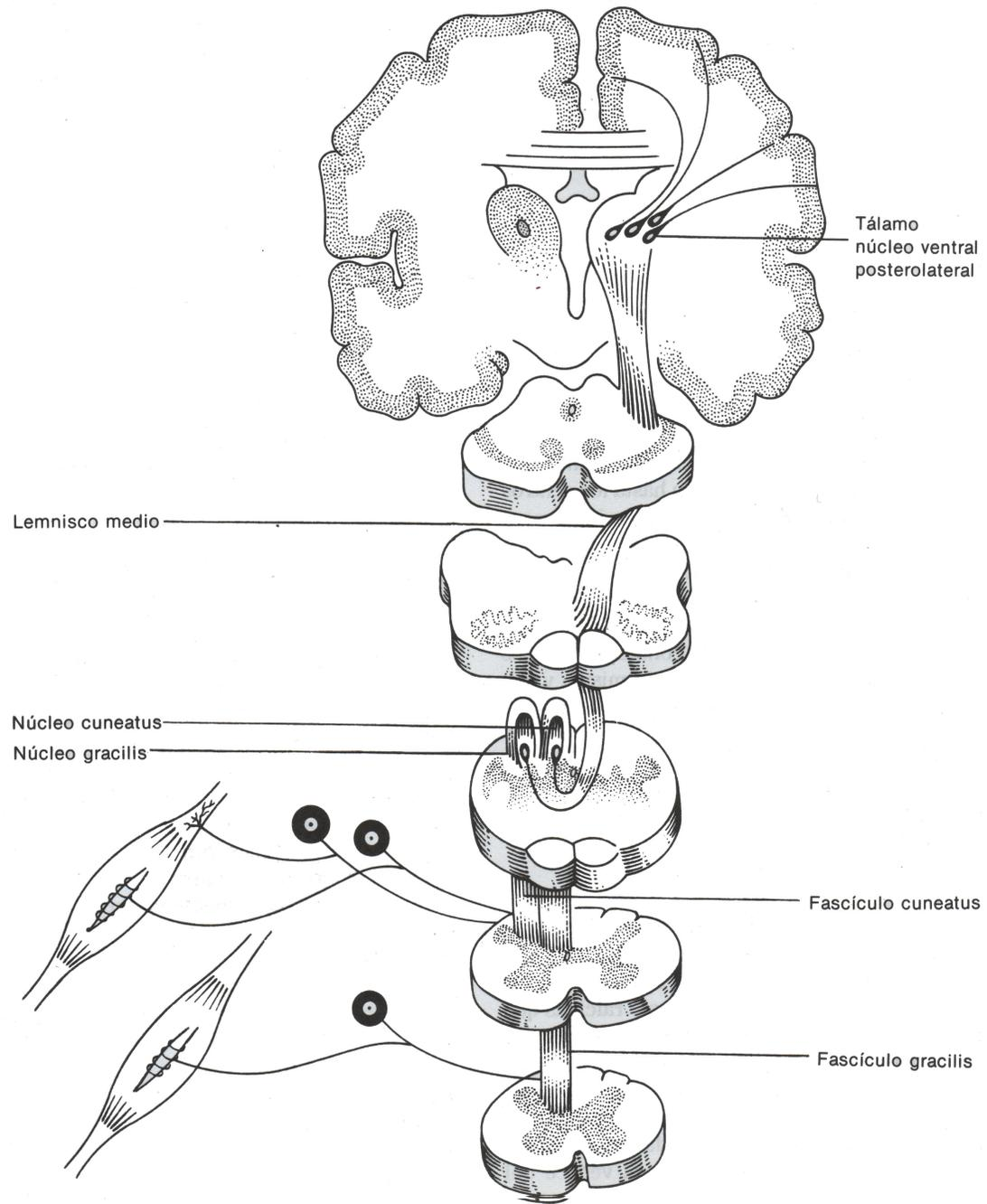

Telencéfalo

Cerebro

II- Cuerpo estriado: núcleos basales

- Relación con corteza motora, tálamo, subtálamo, n. rojo y s. nigra, en la producción de movimientos voluntarios
- Modulación de los movimientos, por inhibiciones selectivas, que de lo contrario resultarían en eferencias masivas e incontroladas



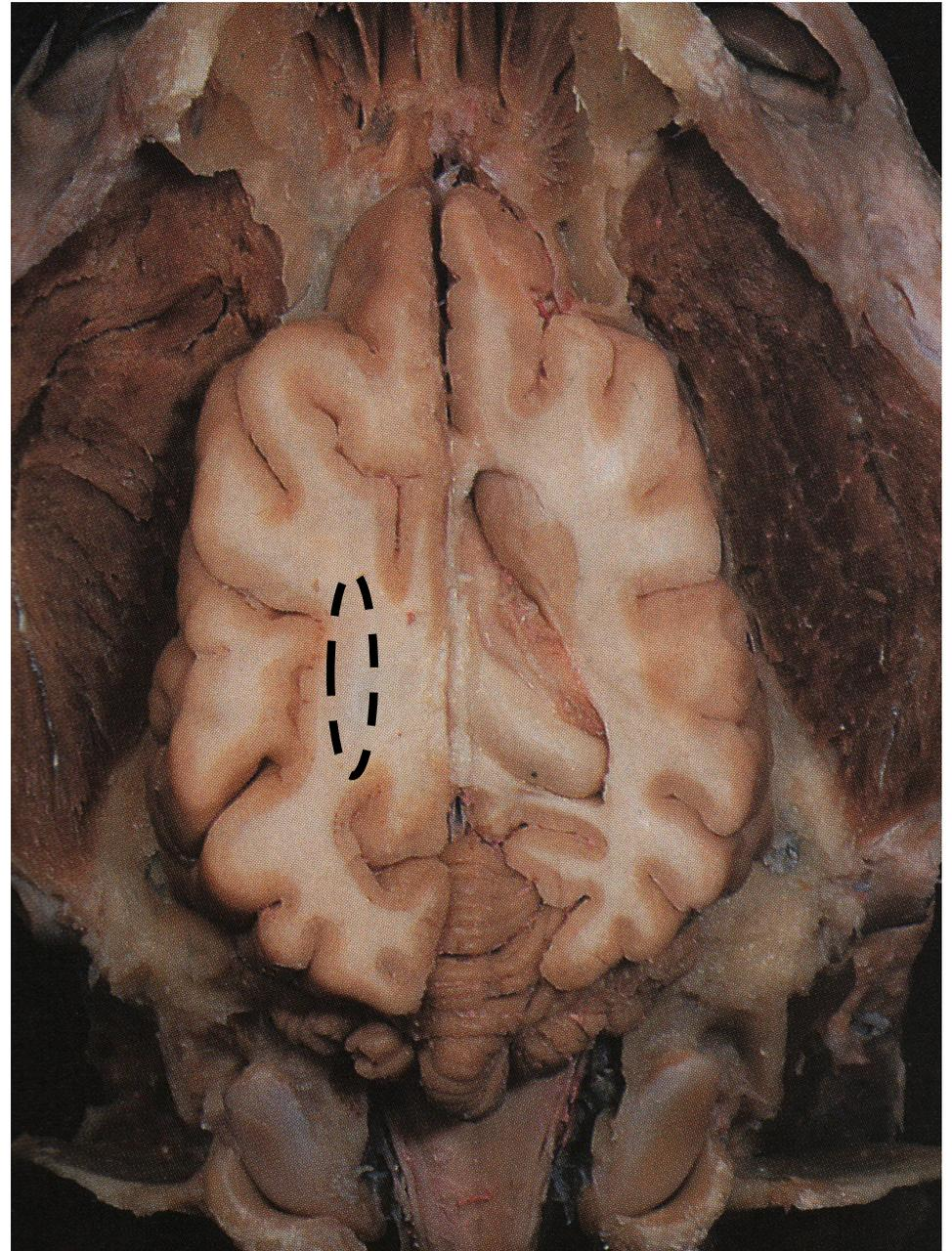

Telencéfalo Cerebro

Hemisferios

I- Fibras

II- Cuerpo estriado

III- Corteza



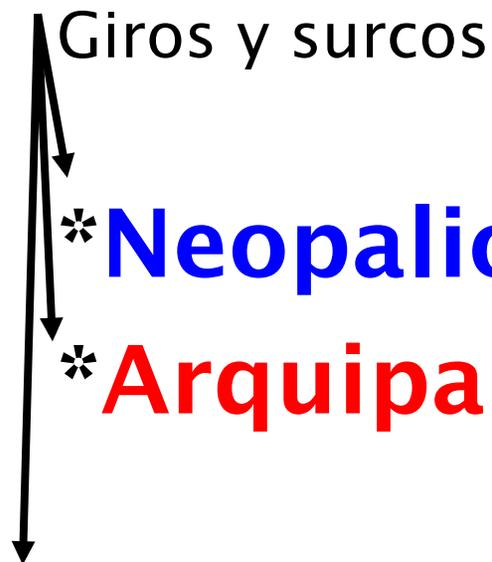

***Neopallio**

***Arquipallio**

***Paleopallio**

Rinencéfalo

p. Límbica

Rinencéfalo basal

Telencéfalo

Cerebro

III- Corteza: Giros y surcos

***Arquipalio** Rinencéfalo
 p. Límbica

***Paleopalio** Rinencéfalo basal

***Neopalio**

Telencéfalo

Cerebro

Rinencéfalo:

- * Porción basal
- * Porción septal
- * Porción límbica

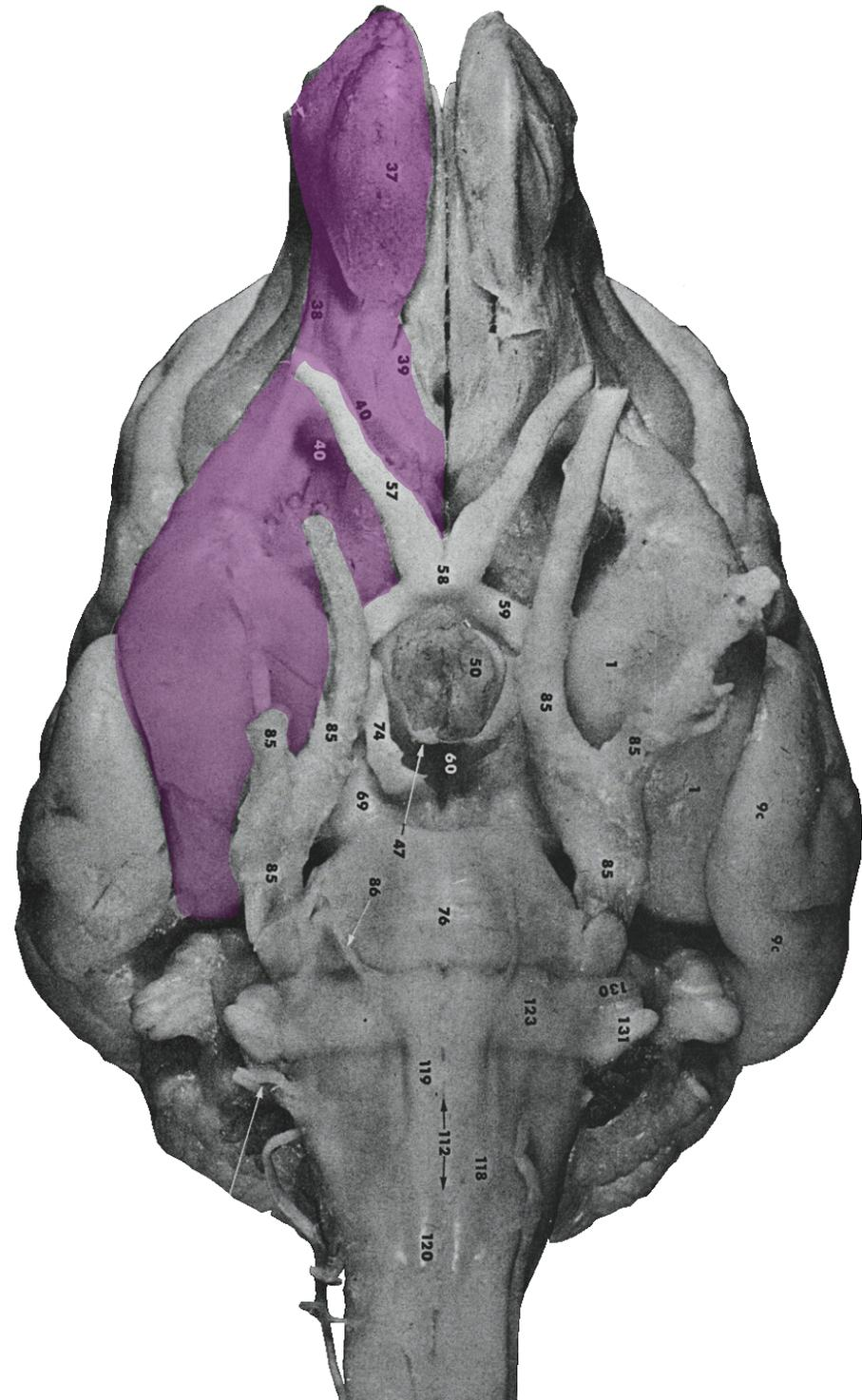

Telencéfalo

Cerebro

Rinencéfalo:

- * **Porción basal**
- * **Porción septal**
- * **Porción límbica**



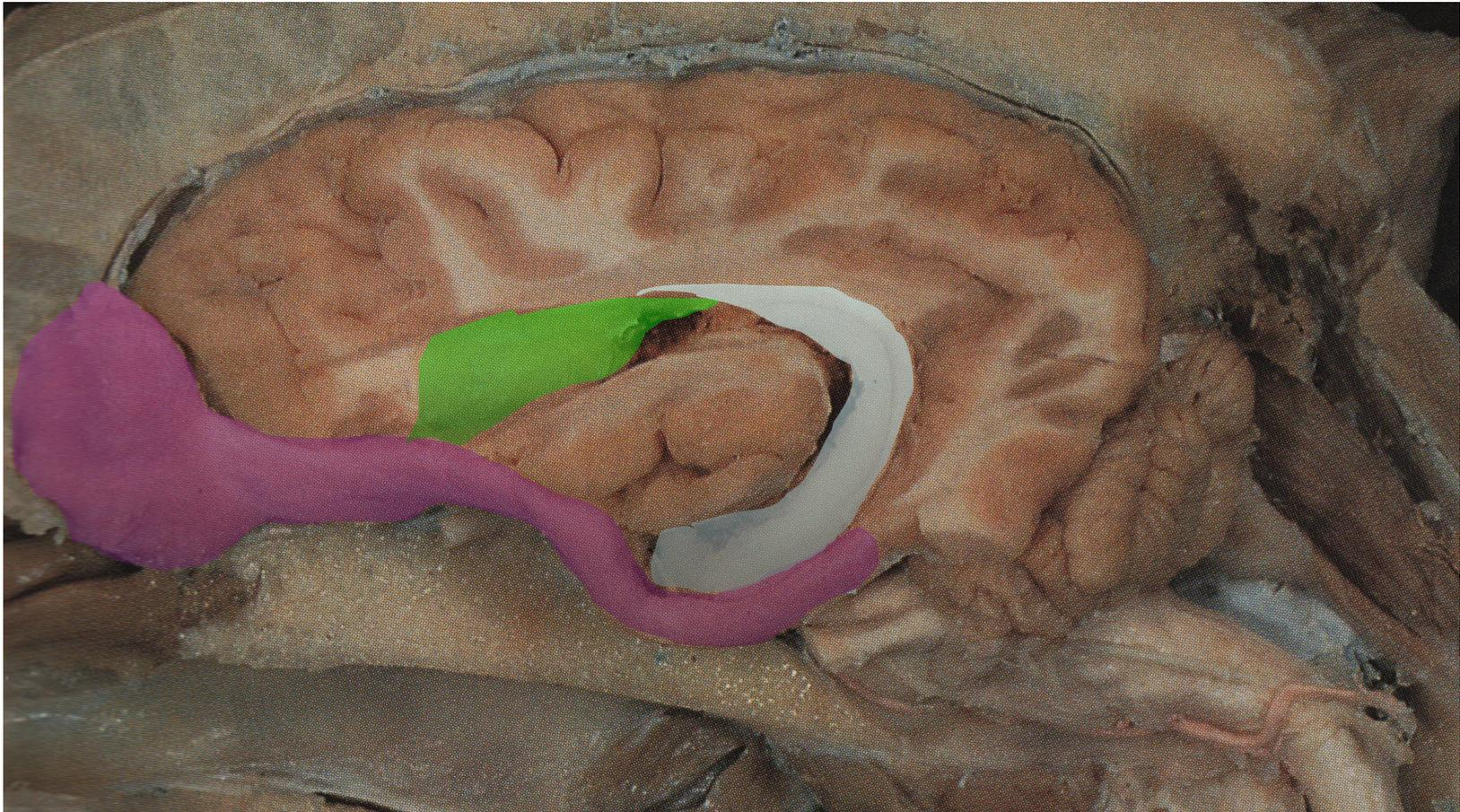

Giros



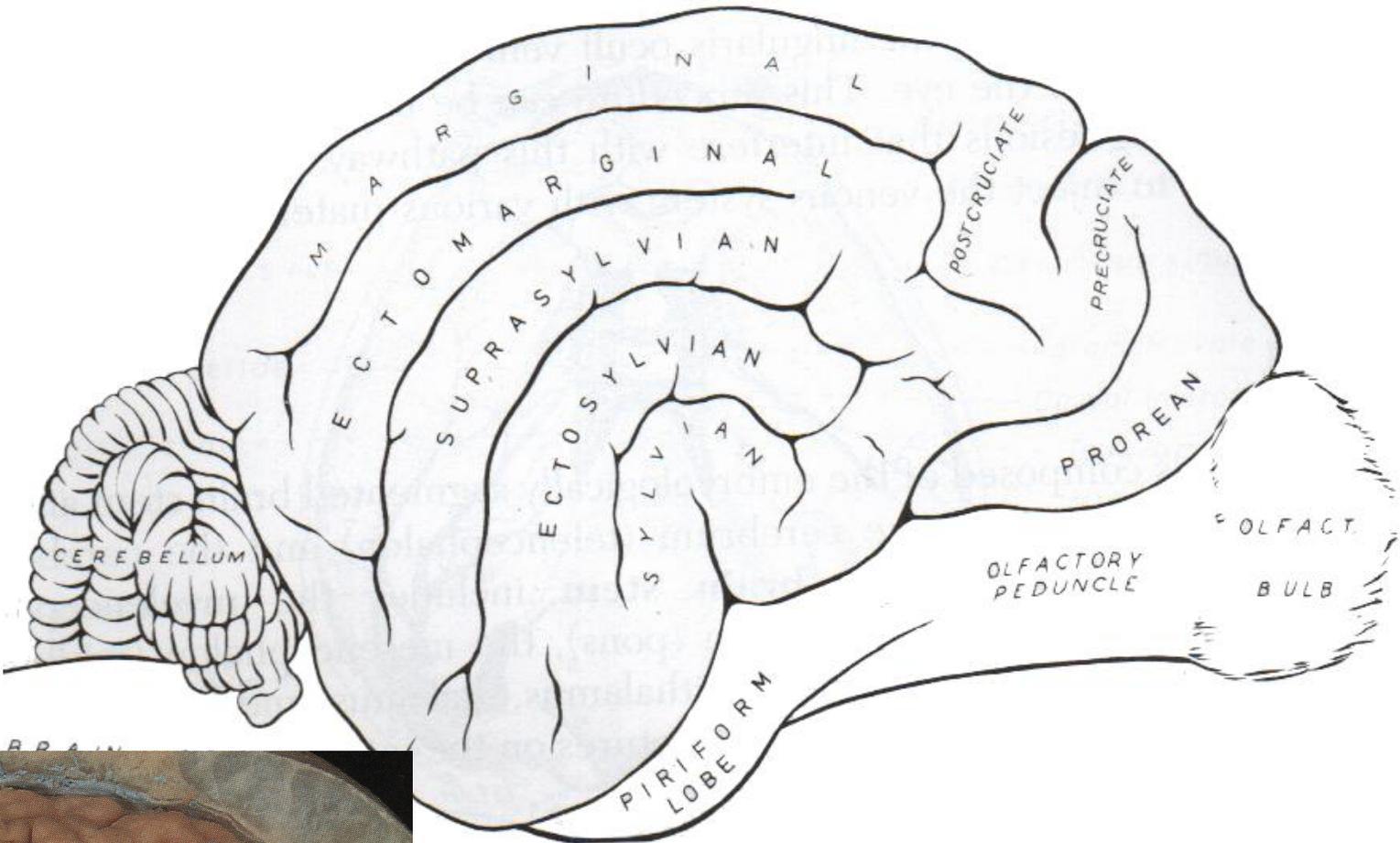

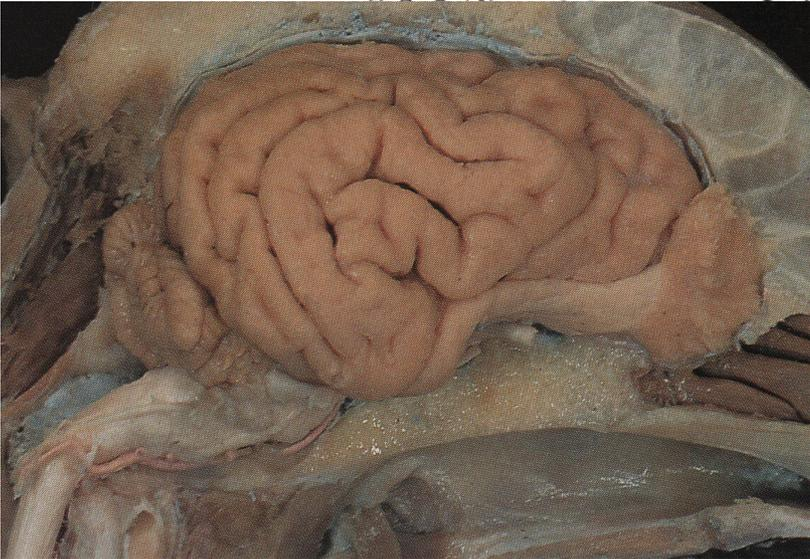

SURCOS



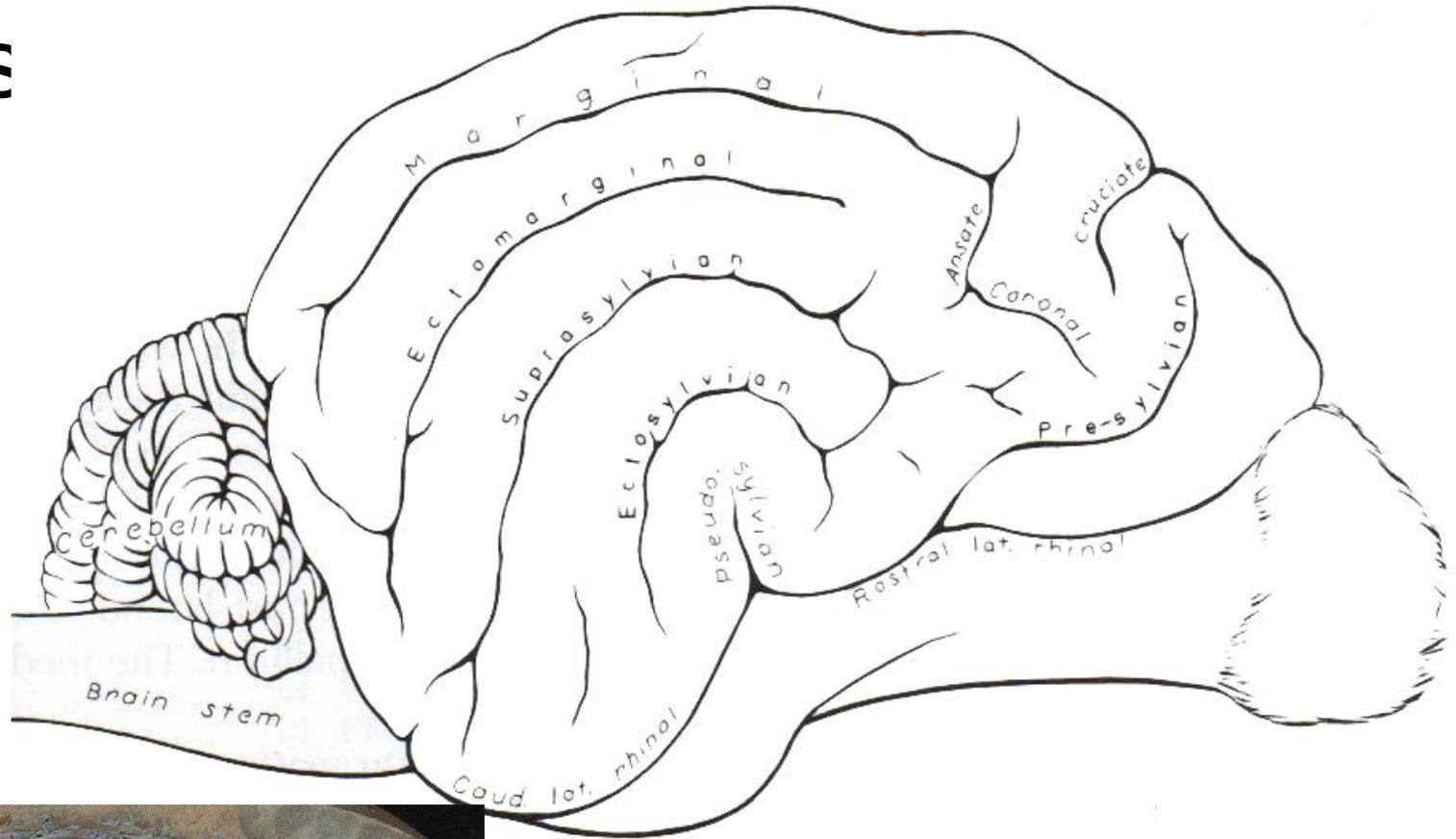

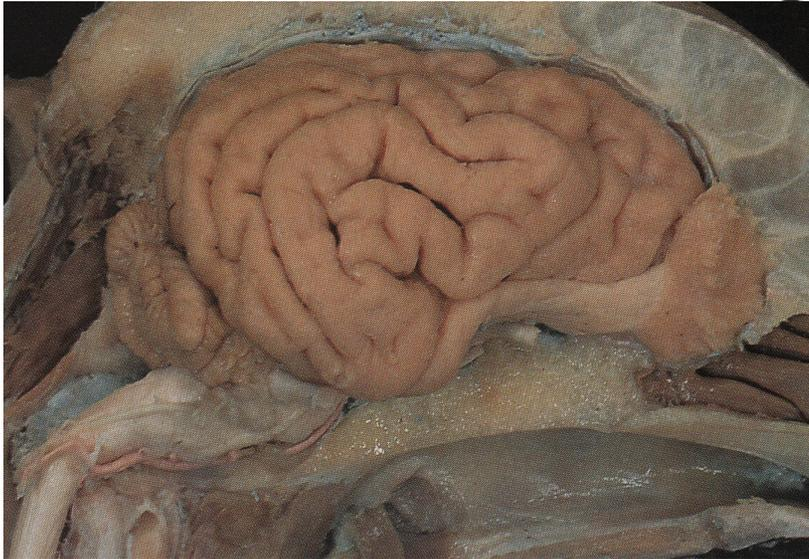

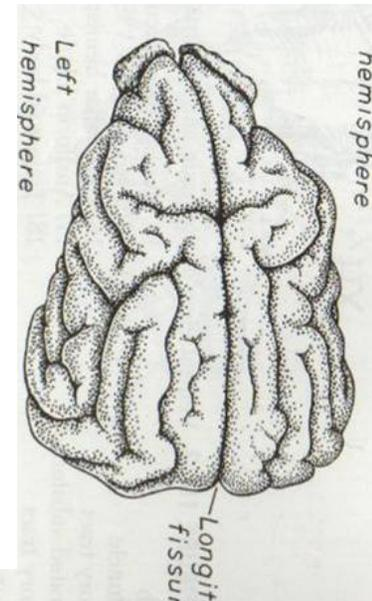

Telencéfalo

Cerebro

Neopallio

Corteza motora: Giro pre y post crucial

Corteza somestésica: Giro suprasilviano rostral , extremo rostral del giro marginal

Corteza auditiva: Giro silviano rostral (lobo temporal)

Corteza visual: Extremo caudal del giro marginal (lobo occipital)

Corteza olfatoria: Lobo piriforme

Corteza asociativa: lobo frontal (20%)



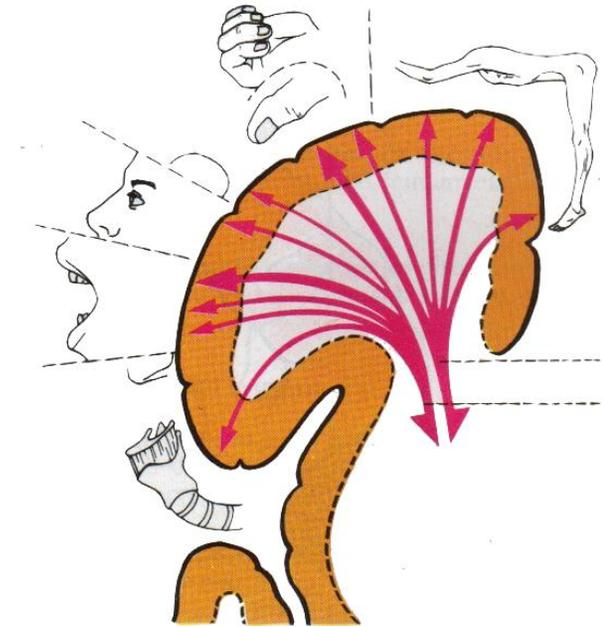

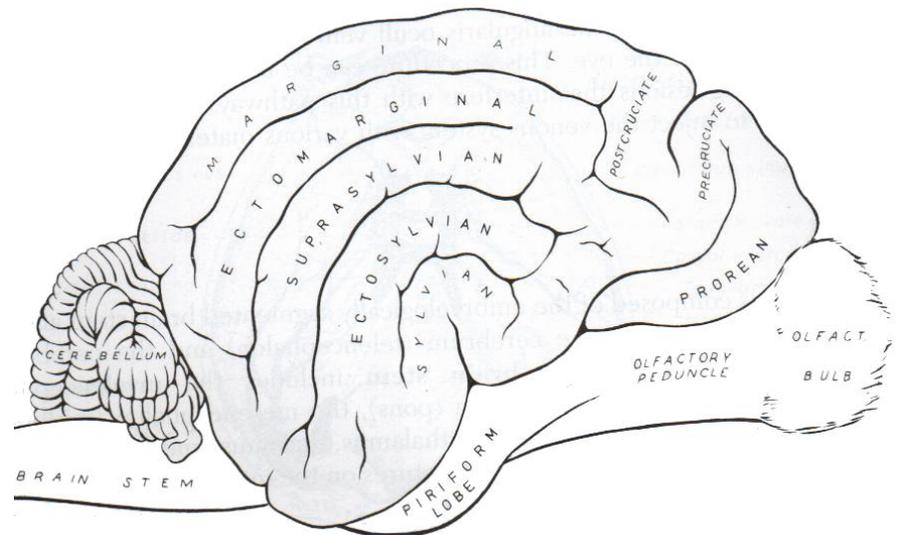

Neopallio - 6 estratos, giros y surcos

- Aferencias - estrato IV

- Eferencias - estrato V , VI

Telencéfalo

Cerebro

Corteza somestésica: Giro suprasilviano rostral ,
extremo rostral del giro marginal)

Corteza motora:
Giro pre y post
crucial

Corteza visual:
Extremo caudal
del giro
marginal (lobo
occipital)

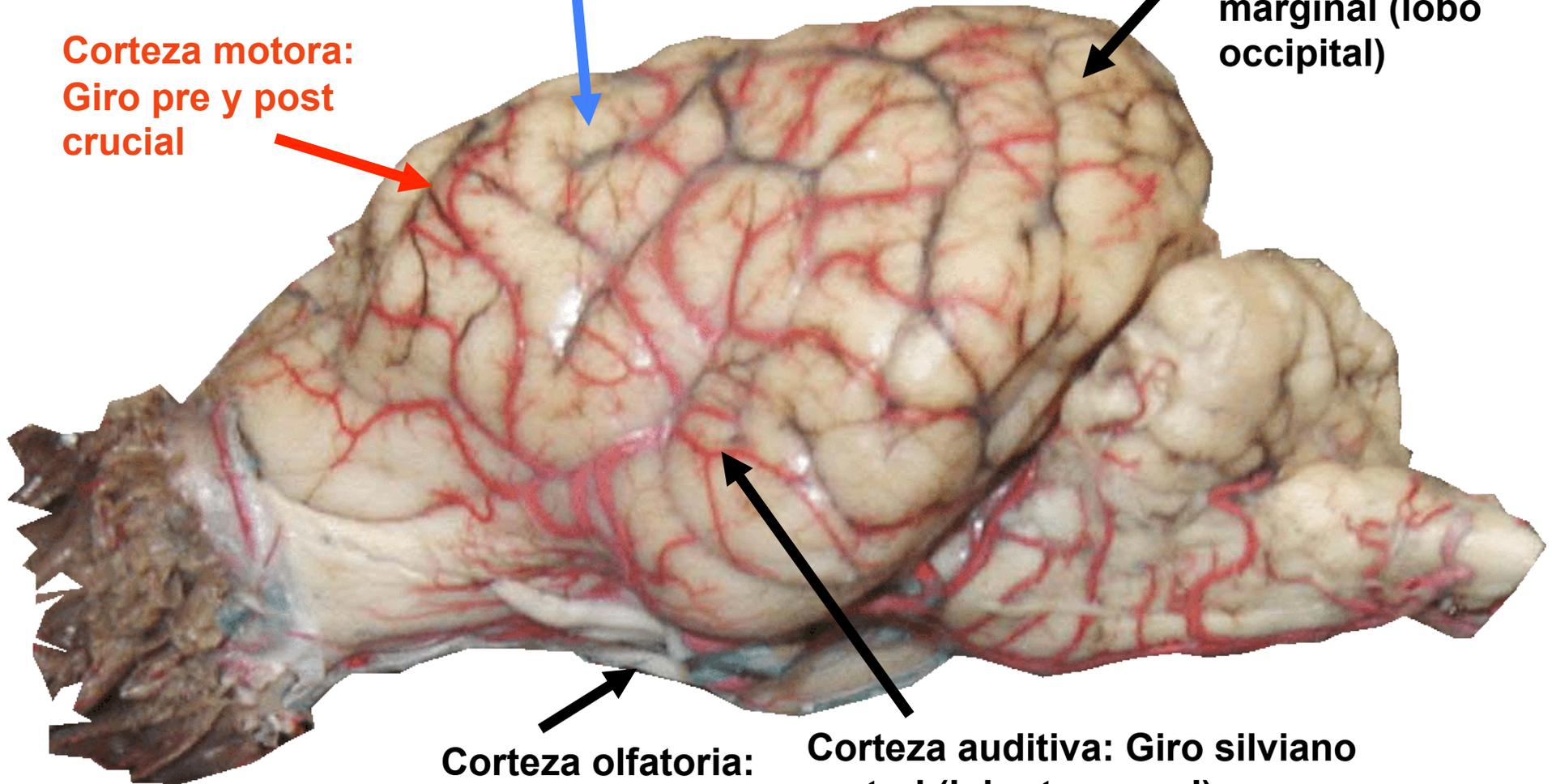

Corteza olfatoria:
Lobo piriforme

Corteza auditiva: Giro silviano
rostral (lobo temporal)



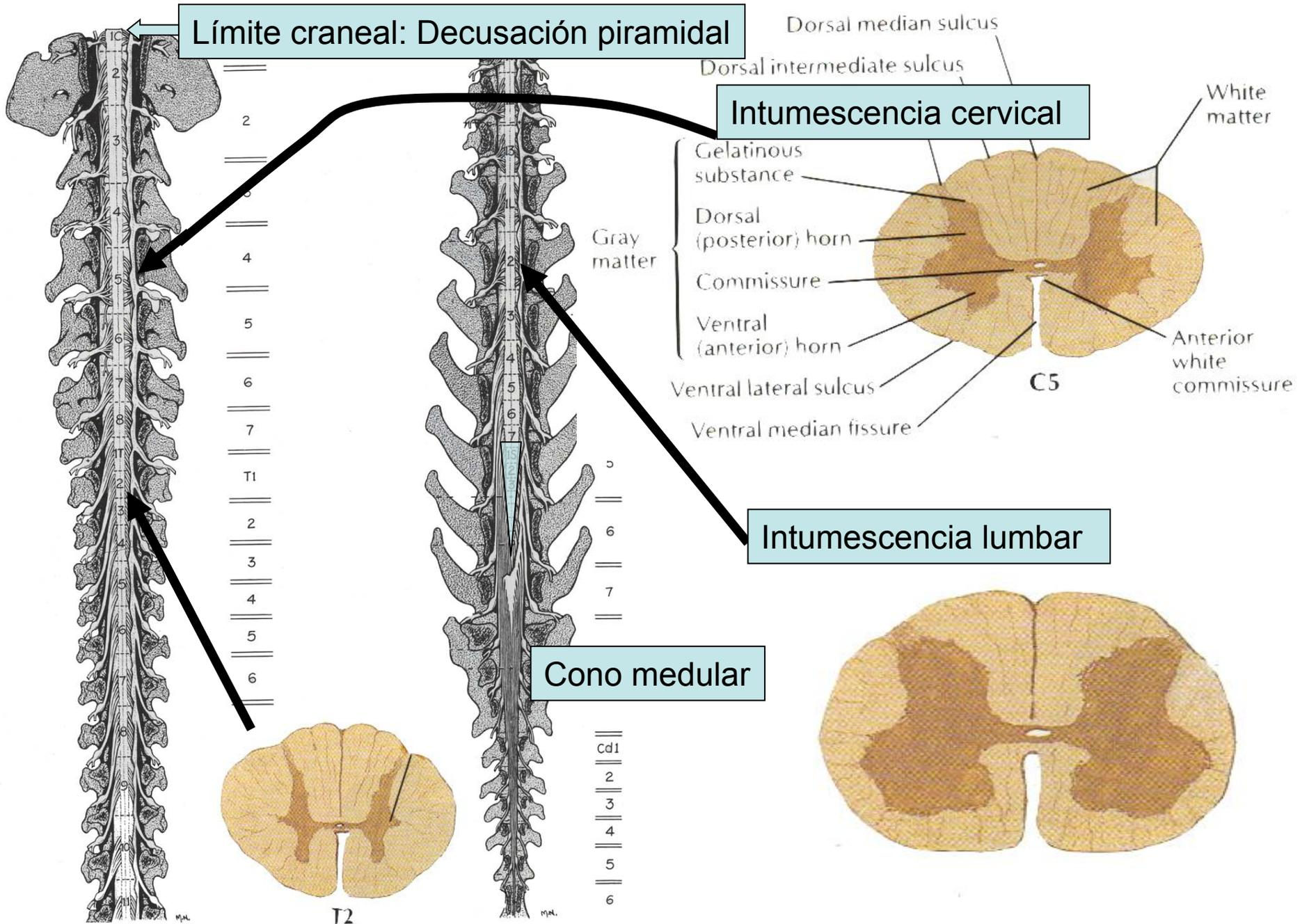

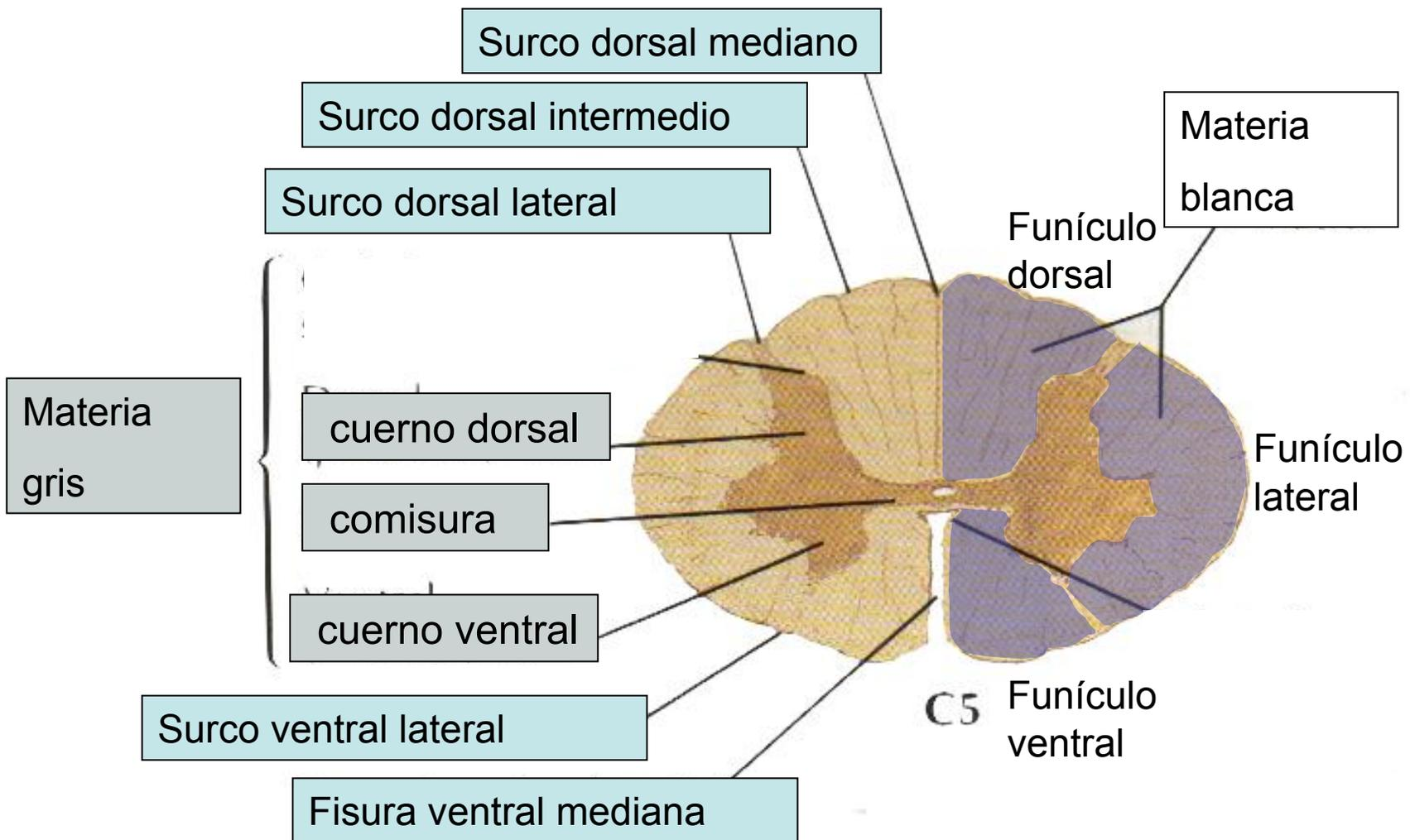

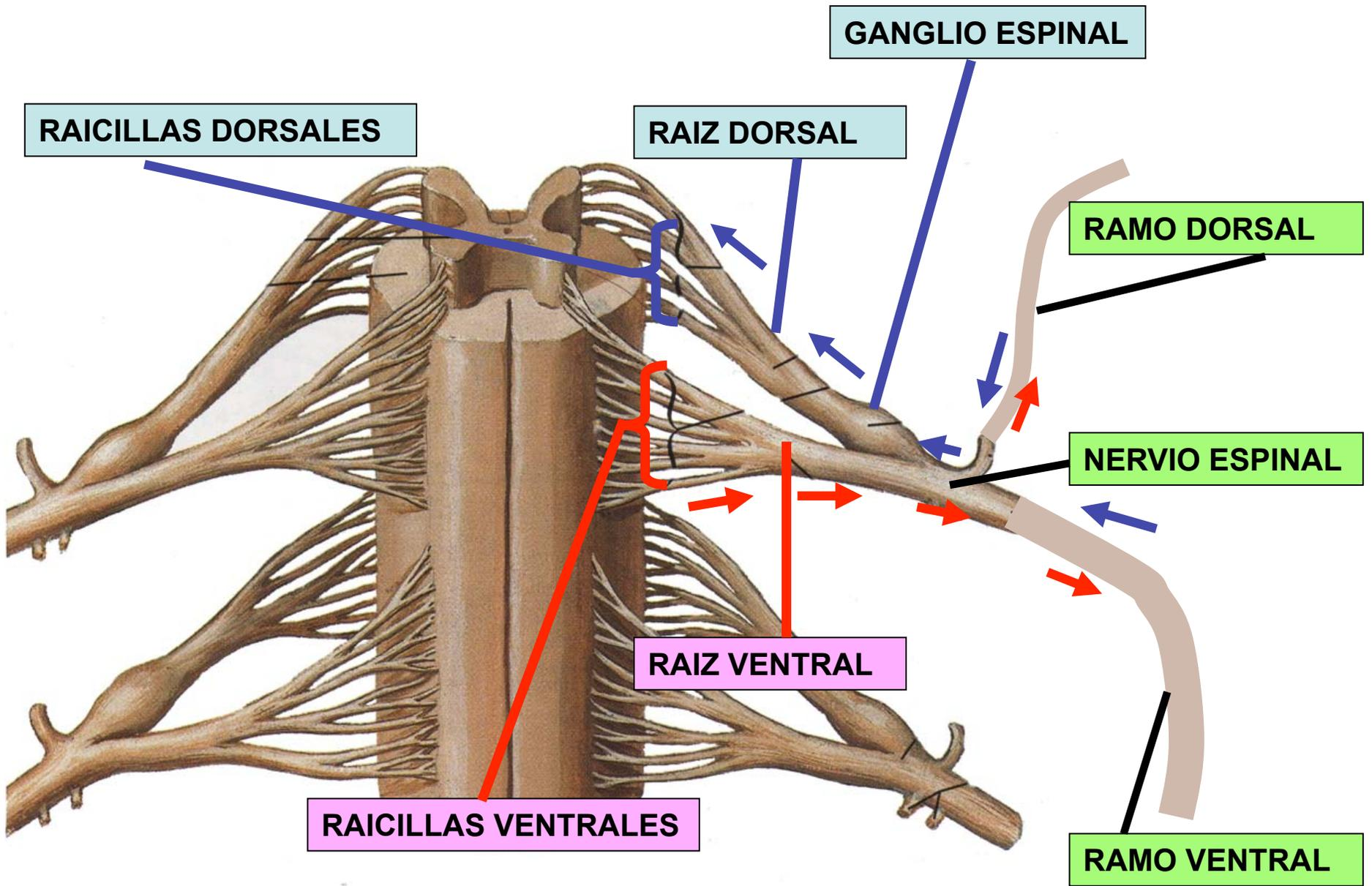

VIAS AFERENTES



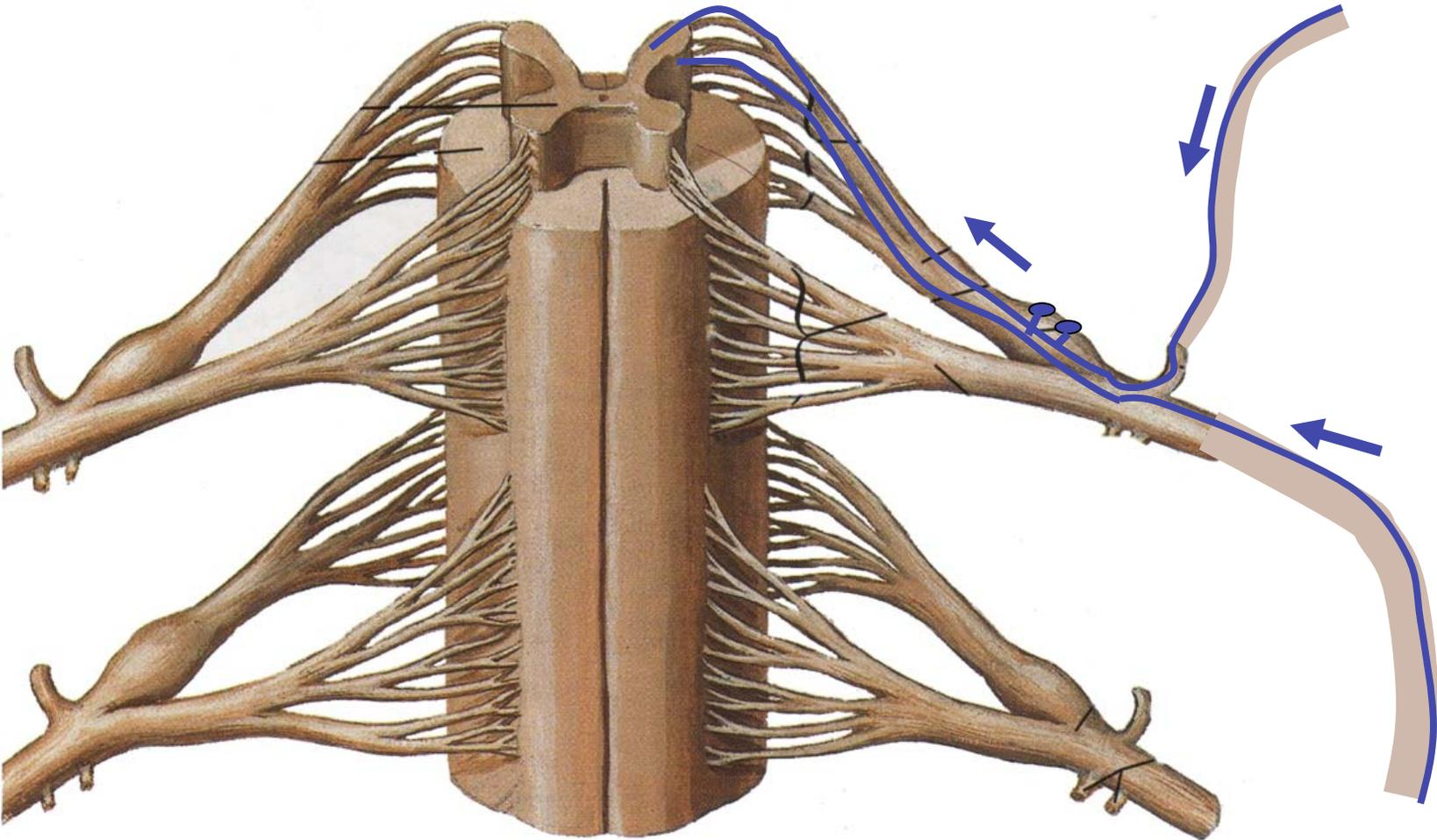

VIAS EFERENTES





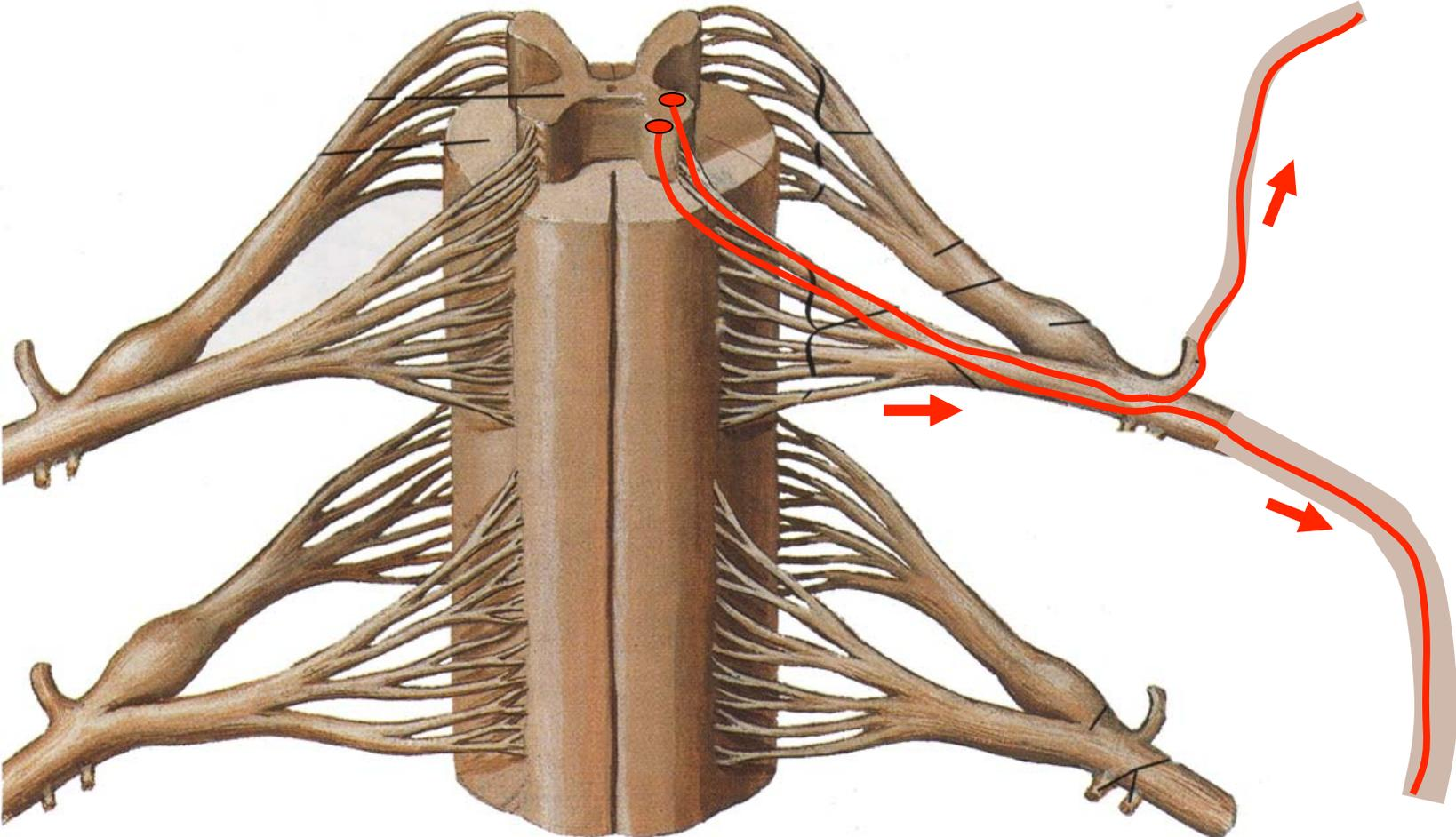

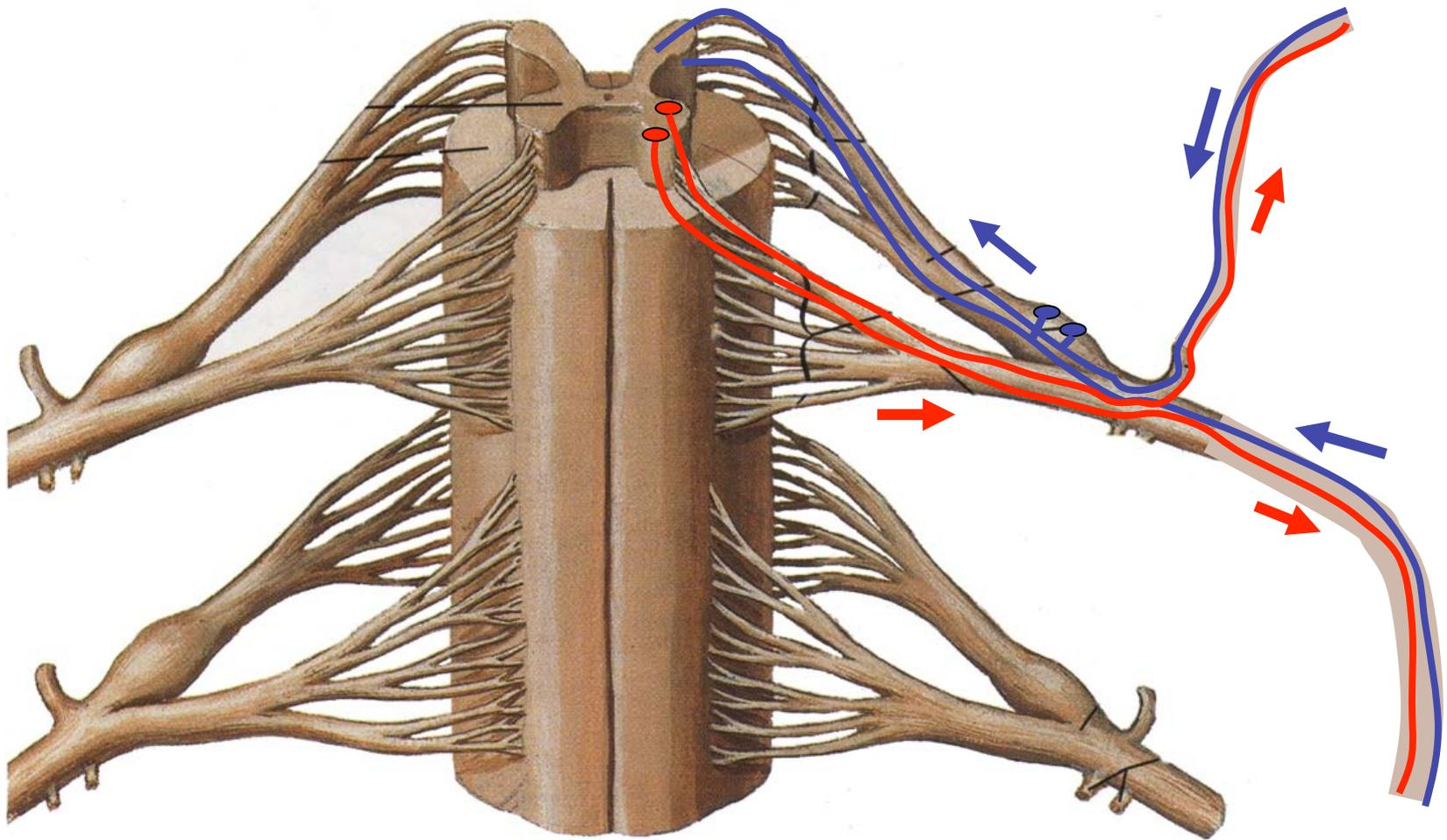

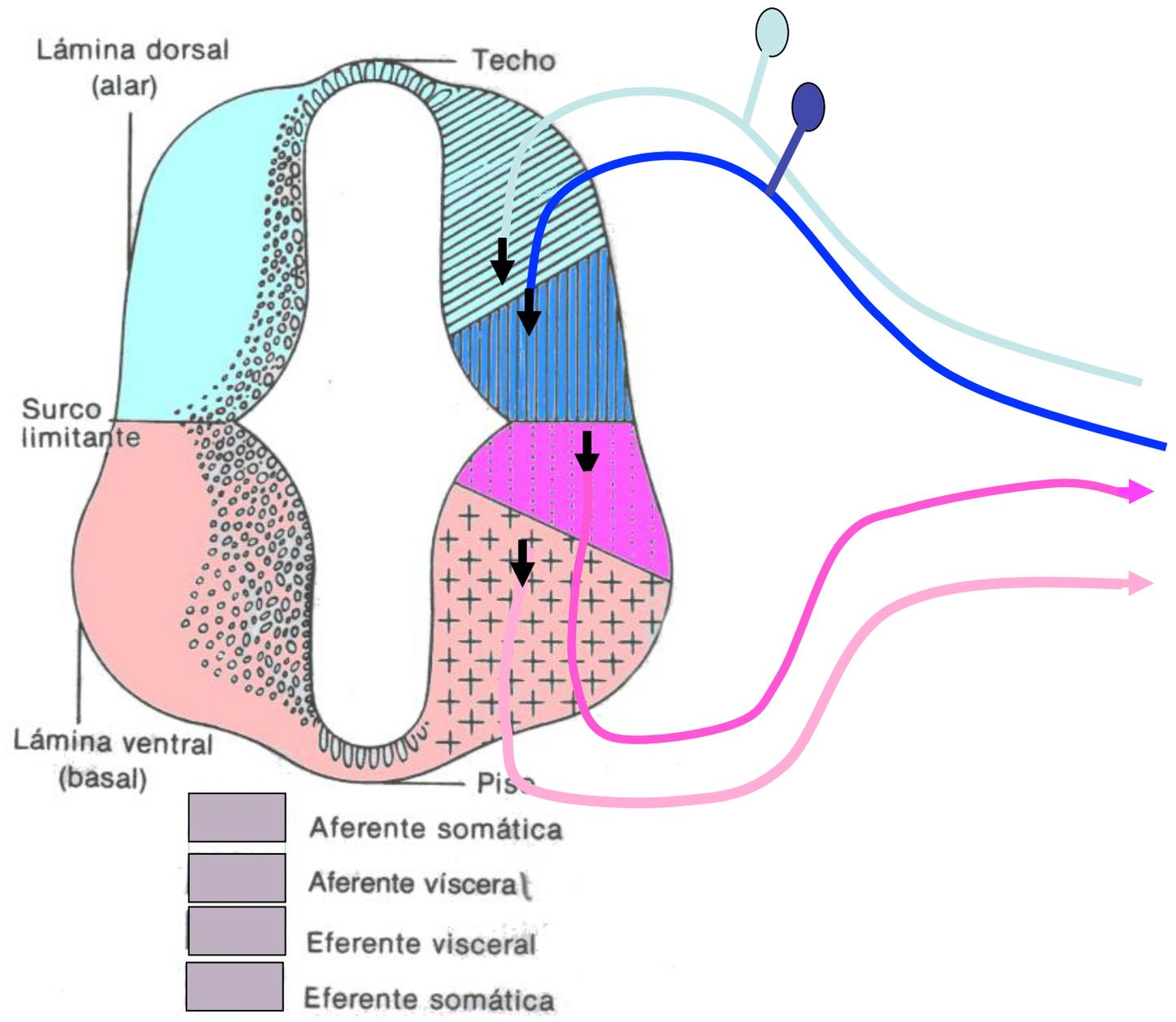

Lámina dorsal (alar)

Techo

Surco limitante

Lámina ventral (basal)

Piso

- Aferente somática
- Aferente visceral
- Eferente visceral
- Eferente somática



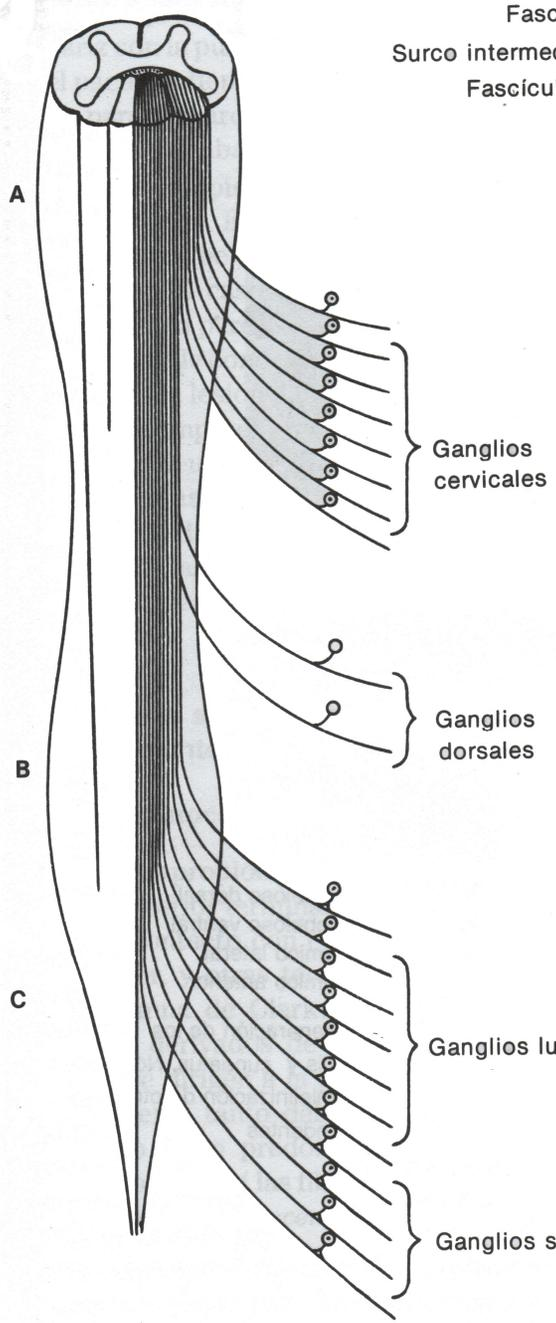

Fascículo gracilis
 Surco intermedio posterior
 Fascículo cuneatus
 Fibras de ganglios sacros
 Fibras de ganglios lumbares
 Fibras de ganglios cervicales



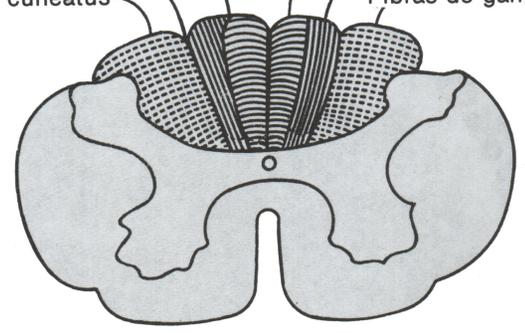

A - Médula cervical



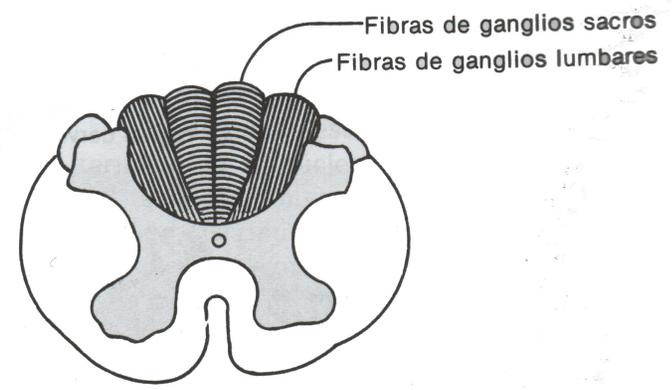

B - Médula lumbar



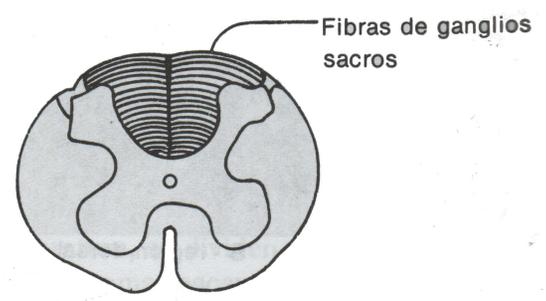

C - Médula sacra

Meninges

Paquimeninge

- * Duramadre

Leptomeninge:

- * Aracnoides
- * Piamadre

Meninges craneanas

Duramadre

Falx cerebral

Tentorio cerebelar membranoso

Diafragma selar



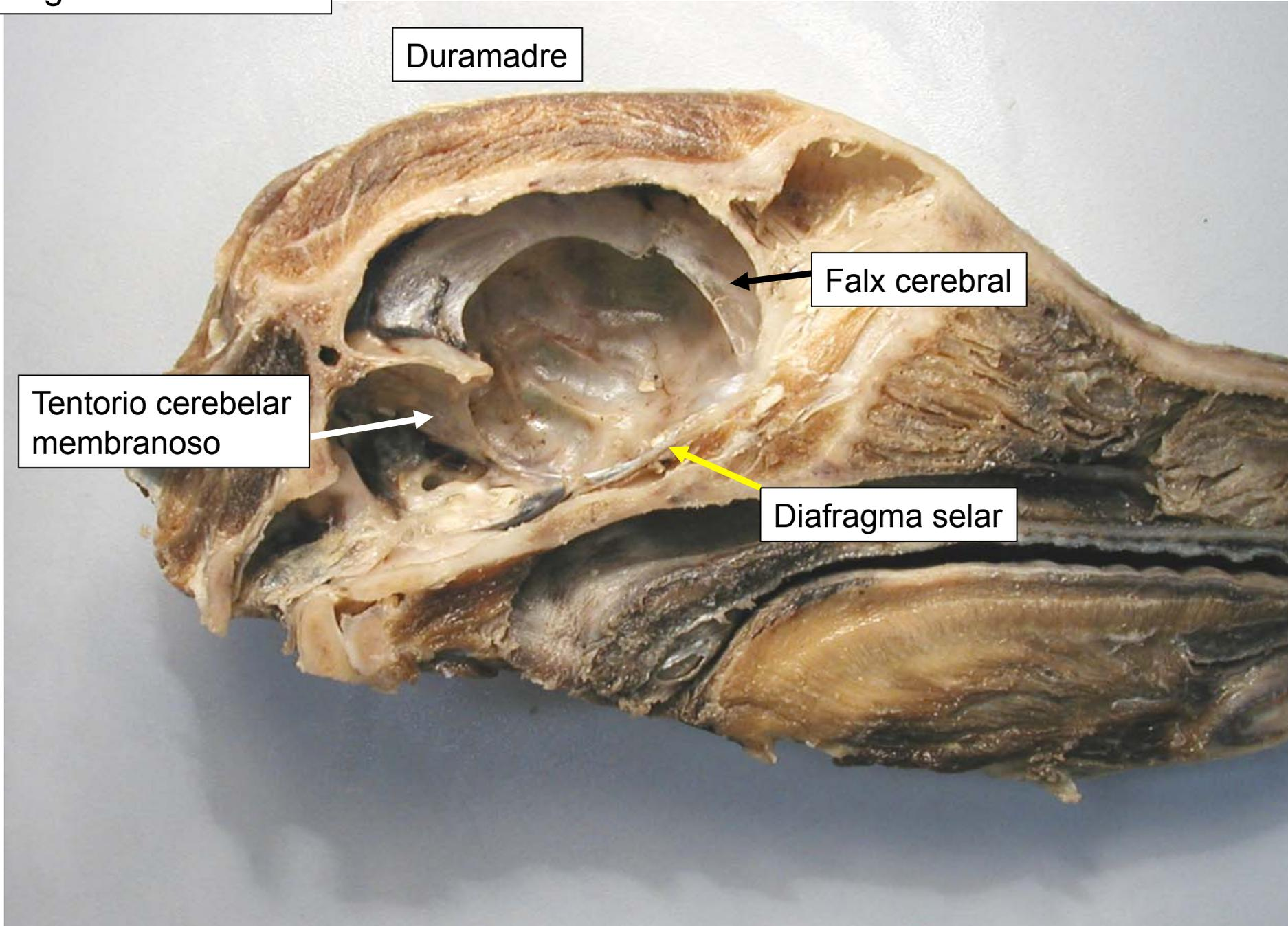

Meninges craneanas



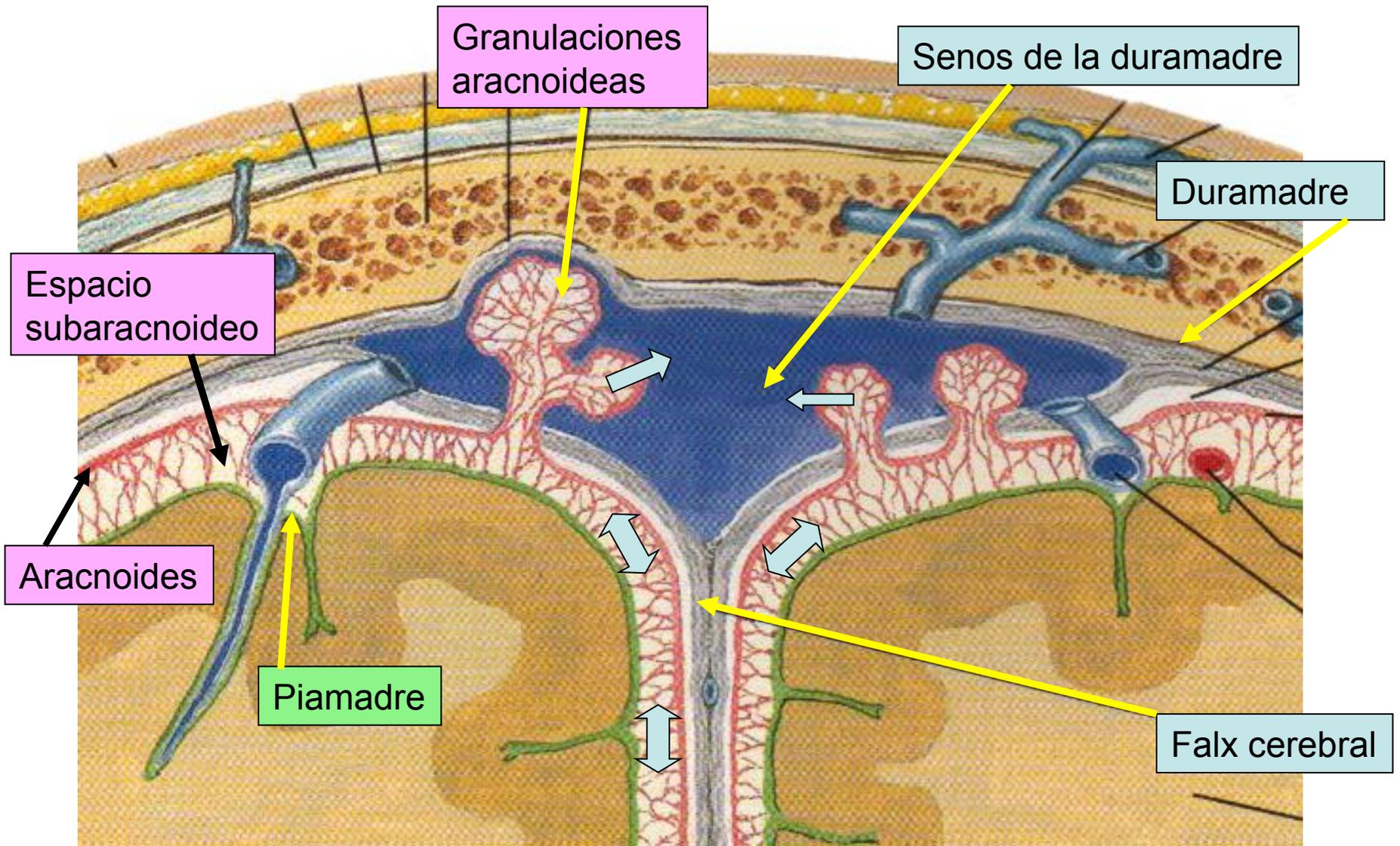

Meninges espinales



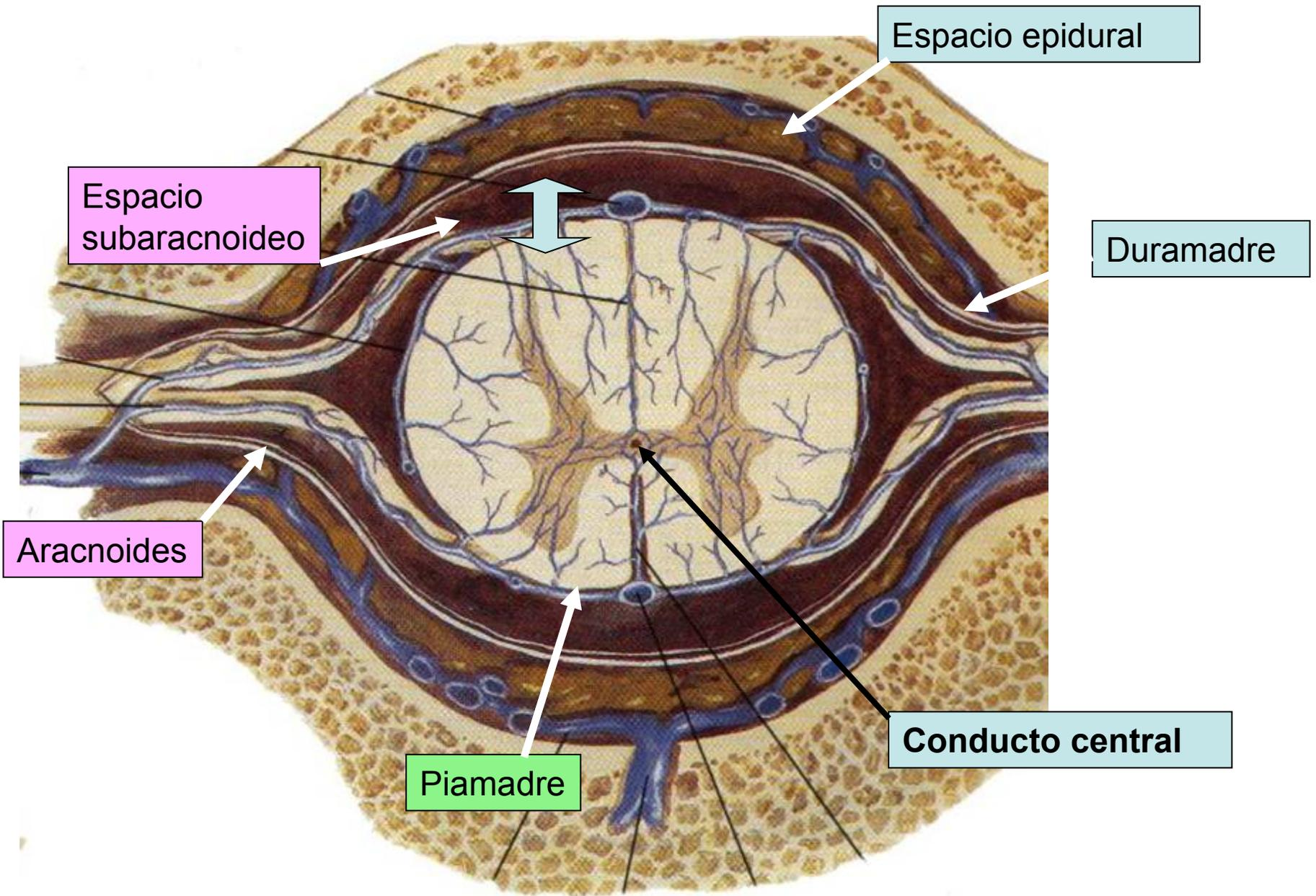

Sistema ventricular encefálico y líquido cerebro espinal



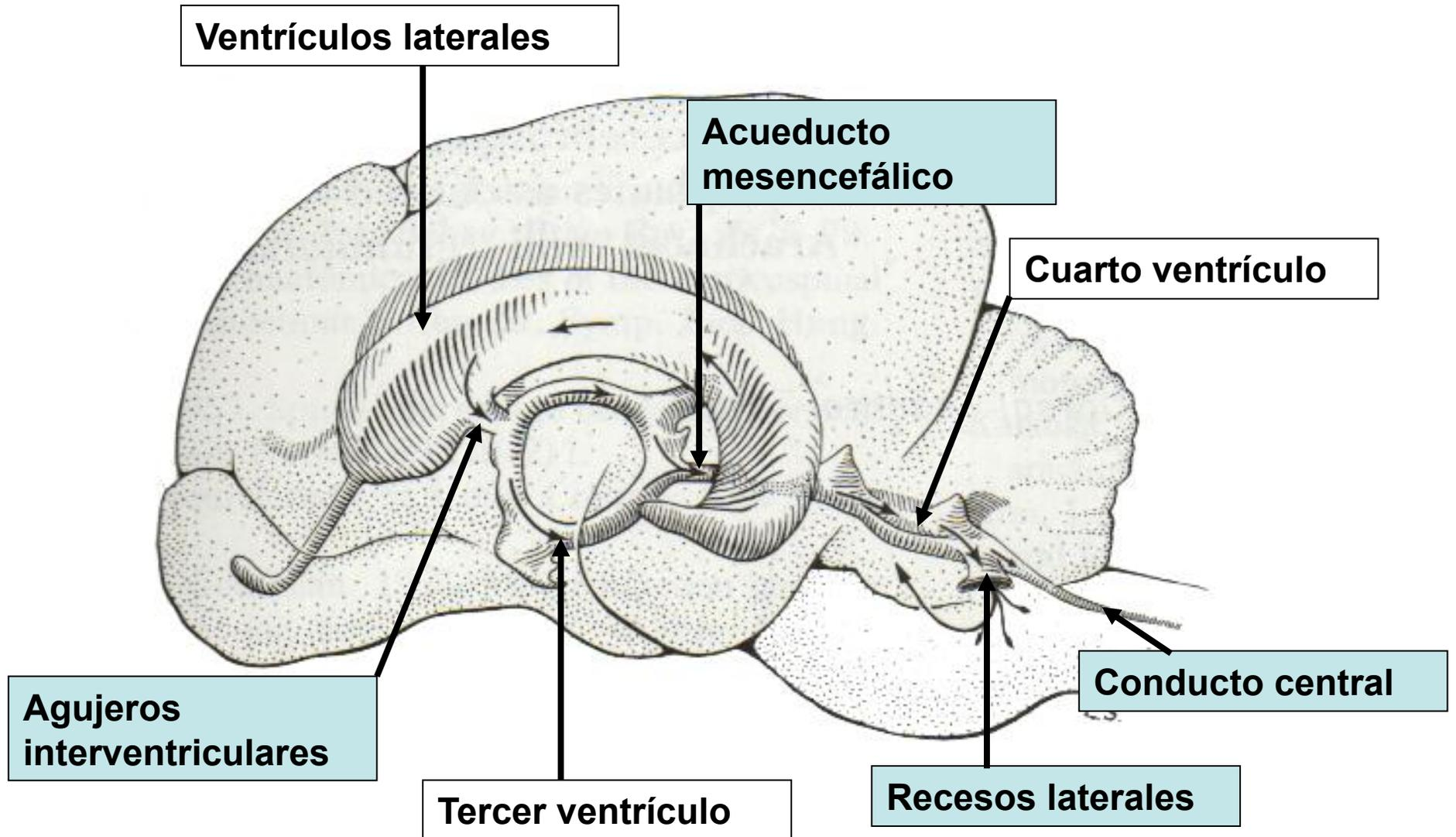

Sistema ventricular encefálico y líquido cerebro espinal

